Efficacy and safety of shockwave intravascular lithotripsy (S-IVL) in calcified unprotected left main percutaneous coronary intervention – short-term outcomes

Piotr Rola¹, Adrian Włodarczak², Jan J. Kulczycki², Matuesz Barycki¹, Łukasz Furtan¹, Maciej Pęcherzewski², Marek Szudrowicz², Szymon Włodarczak², Adrian Doroszko³, Maciej Lesiak⁴

¹Department of Cardiology, Provincial Specialized Hospital Legnica, Legnica, Poland

²Department of Cardiology, The Copper Health Centre (MCZ), Lubin, Poland

³Department of Internal Medicine, Hypertension and Clinical Oncology, Wroclaw Medical University, Wroclaw, Poland

⁴1st Department of Cardiology, Poznan University of Medical Sciences, Poznan, Poland

Adv Interv Cardiol 2021; 17, 4 (66): 344–348 DOI: https://doi.org/10.5114/aic.2021.112524

Abstract

Introduction: Left main (LM) disease is associated with a large myocardial ischemic territory. Calcification with co-existing undilatable lesions is a predictor of poor clinical outcomes following LM percutaneous coronary interventions (PCI).

Aim: To evaluate the safety and efficiency of shockwave intravascular lithotripsy (S-IVL) in highly calcified LM diseases.

Material and methods: The study population consisted of sixteen patients qualified for PCI – mainly males (81.3%) with coronary artery disease (CAD) treated with left main S-IVL PCI due to unsuccessful attempts of plaque modification with a non-compliant (NC) balloon catheter, or rotational devices. Clinical success was defined as effective stent delivery and deployment (with less than < 20% in-stent residual stenosis) with preserved coronary flow TIMI-3 (Thrombolysis in Myocardial Infarction) at the end of the procedure.

Results: The most frequent indication for PCI was acute coronary syndrome (ACS) (62.5%). In these high-risk (average Syntax score 24) patients, clinical success of PCI was achieved in 100% of cases. In the short-term observation, we recorded two major adverse cardiac and cerebrovascular events (MACCE) including one fatal, acute stent thrombosis.

Conclusions: Our data suggest that the use of S-IVL is safe and effective as a bail-out strategy to manage LM lesions resistant to high-pressure NC balloon inflation. Despite encouraging initial results, future large studies with long-term observation are required to evaluate the safety and efficacy of S-IVL in LM stenosis.

Key words: percutaneous coronary intervention, left main diseases, intravascular lithotripsy, calcification, coronary artery diseases.

Summary

Coronary calcifications in the left main disease are associated with the high complexity of percutaneous coronary intervention, increased rate of periprocedural complications, and poorer outcomes. The presence of undilatable lesions, resistance to the high-pressure non-compliant balloon inflation is a rare, but highly demanding clinical scenario. Our data suggests that the use of shockwave intravascular lithotripsy (S-IVL) could be safe and allow for adequate lesion preparation before stent implantation. Despite encouraging results, future large-number studies with a long-term observation are necessary to evaluate the safety and efficacy of S-IVL in left main stenosis.

Introduction

Traditionally, a surgical approach has been dedicated for coronary artery disease (CAD) with significant left

main (LM) stenosis. However, current European guidelines for percutaneous coronary intervention (PCI) [1] support PCI in LM disease when characterized by a low or intermediate Syntax Score. The prevalence of LM ste-

Corresponding author:

Piotr Rola MD, PhD, Department of Cardiology, Provincial Specialized Hospital Legnica, Legnica, Poland, e-mail: piotr.rola@gmail.com Received: 3.11.2021, accepted: 27.12.2021.

nosis is relatively low in patients undergoing routine angiography. However, it is more common in the acute coronary syndrome setting. Furthermore, due to the aging process and numerous comorbidities, the number of patients with a high risk of surgical intervention or disapproving of such therapy is instantly growing [2]. Since left main disease is related to the large myocardial ischemic territory, the high-risk patients are frequently qualified for rescue percutaneous procedures.

Growing evidence indicates improvement in the shortand long-term outcomes of LM-related PCI [3, 4]. However, the efficacy of PCI in highly calcified lesions is poorer [5]. Calcifications complicate all steps of the standard PCI procedure starting from lesion crossing (with a guidewire, balloon, or stent) to inadequate stent expansion. The crucial point to avoid these unfavorable clinical events is aggressive plaque modification before coronary stent implantation. Numerous strategies and dedicated devices aiming at appropriate lesion preparation of calcified plaques have been implemented in clinical practice [6].

Mentioned devices can be assigned to two main categories. First, balloon-dependent (non-compliant (NC), ultrahigh-pressure balloon (OPN), or cutting/scoring catheters) devices focus on the exertion of internal pressure on the lesion. Second, atherectomy-dependent (rotational, laser, and orbital) devices focus on defragmentation and removal of atherosclerotic plaque. Although the success rate of these strategies is high and reaches over 90.0% [7], still all of them have some limitations.

Therefore, clinical trials focused on new methods of calcified plaque modification are eagerly undertaken. Recently, a novel device has been proposed – Shockwave C2 Intravascular Lithotripsy (S-IVL) (Shockwave Medical Inc, Santa Clara, United States), which is a balloon-based coronary system for IVL transforming electrical energy into mechanical energy, leading to profound defragmentation of calcium deposits. The evidence for the efficacy and safety of S-IVL is mainly provided by studies in the field of peripheral arterial atherosclerosis and a few real-life registries [8]. Furthermore, patients with LM disease are significantly underrepresented or had been excluded from the studies.

Aim

Therefore, we designed this study to evaluate the efficacy and safety of S-IVL in the management of calcified unprotected left main stenosis.

Material and methods

In this retrospective observational registry, we included patients from two cooperative cardiac centers. All subjects had moderate or severely calcified LM stenosis with a clinical indication for PCI (heart team judgment, ongoing ischemia or patient's volition). Due to initial unsuccessful attempts of plaque modification by other devices (including the NC balloon catheters or rotational devices) the S-IVL was applied. We performed all PCI procedures between May 2019 and May 2021.

Unsuccessful plaque modification was defined as significant under-expansion (20% of balloon diameter at least 18 atm inflation) on a NC balloon (sized 1 : 1 to the reference vessel diameter) despite initial aggressive plaque modification maneuvers.

Baseline and final coronary angiograms were recorded and analyzed. Post-procedural evaluation (quantitative coronary angiography) was performed using angiographic software – Artis ZEE (Siemens Healthcare, Erlangen, Germany). Measurements were performed using the same single worst-view projection. The catheter tip was used for initial calibration.

We assessed calcific deposits angiographically as mild (spots), moderate (involving \leq 50% of the reference lesion diameter), or severe (involving > 50% of the reference lesion diameter). There were no vessel-related exclusion criteria regarding lesion anatomy, length, tortuosity, severity, or prior stent placement.

The study evaluated the safety and efficiency of S-IVL in LM disease. Therefore, the study had two primary endpoints: clinical success and subsequently the safety-related outcomes. Clinical success was defined as effective stent delivery and deployment (with less than 20% instent residual stenosis [9, 10]) with preserved Thrombolysis in Myocardial Infarction (TIMI) 3 flow at the end of the procedure.

Safety outcomes were defined as procedural complications (coronary perforation, slow or no reflow, new coronary thrombus, ventricular arrhythmias, vessel closure, inability to deliver the stent or inappropriate expansion) as well as device failure (inability to cross the lesion, malfunction, or rupture). Major adverse cardiac and cerebrovascular events (MACCE) were defined as an myocardial infarct, cerebrovascular events, major bleeding, need for repeated revascularization, or death in accordance with a definition proposed in the fourth universal definition for myocardial infarction [11]. Clinical follow-up was obtained by telephone contacts or personal visits at the 30th day after the index procedure (additional 6 and 12 months follow-up is ongoing and will be reported when completed).

Results

The study population consisted of 16 patients, mainly males (81.3%) with CAD treated with left main S-IVL PCI. The vast majority of patients had a high-risk profile with a high prevalence of risk factors and previous cardiac history. The most frequent indication for PCI was acute coronary syndrome (10 (62.5%)). The mean left ventricular ejection fraction was 49.5 \pm 18.1%. In 1 case, we performed PCI with the support of a ventricular assist device – Impella (Abiomed, Danvers, Massachusetts). Subsequently, two subjects required periprocedural use of catecholamines. **Table I.** Clinical, procedural, and postprocedural characteristics of the study population (n = 16)

Parameter	Overall
Age	71.1 ±6.7
Gander – male (ratio)	13 (81.3%)
Diagnosis:	
Stable angina	6 (37.5%)
Unstable angina	2 (12.5%)
NSTEMI	7 (43.8%)
STEMI	1 (6.2%)
Hypercholesterolemia	16 (100%)
Diabetes	10 (62.5%)
Hypertension	14 (87.5%)
Kidney failure	6 (37.5%)
Post PCI status	8 (50.0%)
Primary diagnosis MI	6 (37.5%)
Syntax score	24.0 ±12.9
Syntax score II – PCI	37.8 ±14.8
Syntax score II – CABG	37.4 ±10.8
LVEF	49.5 ±18.1%
Primary lesion	14 (87.5%)
Stent underexpansion	2 (12.5%)
Primary rotablation	1 (6.2%)
Previously predilatation	16 (100%)
Predilatation pressure [atm]	20.8 ±2.2
IVL diameter [mm]	3.4 ±0.4
Number of pulses	46.8 ±27.5
Postdilatation	14 (87.5%)
Postdilatation pressure [atm]	21.8 ±1.4
Initial stenosis diameter (%)	83.7 ±9.1
Post-PCI stenosis diameter (%)	6 ±10.5
Number of DES per procedure	2.3 ±1.6
PCI technique:	2.0 2.10
Provisional stent	11 (68.7%)
ТАР	2 (12.5%)
Culotte	1 (6.2%)
Total DES length [mm] per procedure	47.1 ±27.2
Number of DEB inflation	2 (12.5%)
OCT/IVUS guided PCI	4 (25%)
Clinical success	16 (100%)
Radial access	13 (81.2%)
Femoral access	3 (18.8%)
6F guide catheter	5 (31.2%)
7F guide catheter	11 (68.7%)
Radiation doses [mGY]	1833.3 ±478.8
Contrast amount [ml]	252.9 ±73.1
In-hospital MACCE	1 (6.2%)
30-days after procedure MACCE	2 (12.5%)
so days after procedure made	2 (12.370)

STEMI – ST-elevation myocardial infarction, NSTEMI – no ST-elevation myocardial infarction, LM – left main, LAD – left anterior descending, Cx – circumflex artery, RCA – right coronary artery, IVEF – left ventricular ejection fraction, CTO – chronic total occlusion, IVL – intravascular lithotripsy, DES – drug eluting stent, DEB – drug eluting balloon, OCT – optical coherence tomography, IVUS – intravascular ultrasound, MACCE – major adverse cardiac and cerebrovascular events. Most procedures were performed using the 7F 11 (68.7%) and radial access 13 (81.2%). After pre-treatment with high-pressure NC balloon catheter inflation, the S-IVL balloon was delivered into a body of a lesion in all treated subjects. Additionally, in 1 case, rotational atherectomy was performed. The S-IVL balloon was sized (3.4 \pm 0.4 mm angiographically (balloon/vessel ratio 1 : 1) with an average pulse number of 46.8 \pm 27.5 per procedure.

All patients achieved PCI-related clinical success with the average post-PCI stenosis of 6%. There was no coronary perforation, impaired flow, thrombus formation, or ventricular arrhythmias. There were 2 cases of MACCE in the 30-days follow-up period. One lethal in-stent thrombosis occurred during the in-hospital observation period (5 days after a PCI). The second was a death for an unknown reason 14 days after discharge (patient with a high number of comorbidities and low left ventricular ejection fraction (LVEF) (25%) – primarily qualified for scheduled cardioverter-defibrillator (ICD) implantation). Table I contains the basic clinical and procedural characteristics of all cases included in the study. Examples of S-IVL–LM procedures are presented in Figure 1.

Discussion

Current guidelines [1] strongly recommend revascularization in all patients with \geq 50% stenosis of the LM. Lesions in this location are often symptomatic due to large myocardial ischemia territory resulting in high prognostic risk. Moreover, calcifications in left main disease are one of the strongest mortality predictors [12]. Notably, the presented registry includes these high-risk patients with clinical indications for PCI and co-occurring initial unfavorable results of lesion preparation with a non-compliant balloon. Nowadays, atherectomy techniques are often used in such cases. Compared to classical balloon-dependent devices, rotational atherectomy [13] and orbital atherectomy [14] are associated with an increased procedural success rate, especially when severe calcifications occur.

Despite the substantial amount of evidence regarding the efficacy of rotational devices, data on the treatment of LM stenosis are scarce. Due to numerous safety concerns, mainly slow flow or perforation with subsequent sudden hemodynamic deterioration, patients with LM disease are often excluded from studies or receive surgical treatment. Data from small observational RA registries [15–17] suggest favorable short-term results, with in-hospital rate of MACCE in the range 5.8–13.4% and in-hospital death from 2.8% to 5.9%. Analogous data regarding orbital atherectomy are limited [18], but they suggest similar efficacy and safety [19].

The armamentarium for optimal lesion preparation in bail-out settings of "undilatable lesion" has recently been enlarged and the preliminary data on S-IVL effects

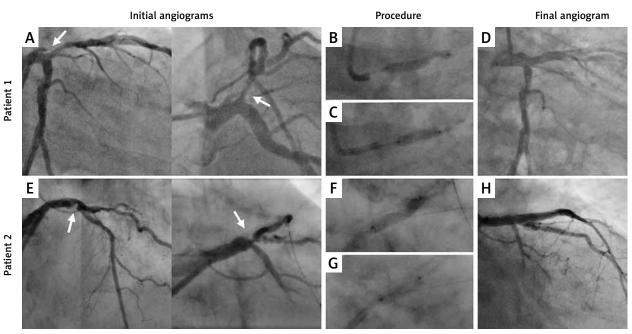

Figure 1. Selected procedures of S-IVL-LM-PCI. A – Initial LM lesion, B – NC balloon underexpansion, C – S-IVL inflation, D – final post PCI angiogram, E – initial LM lesion, F – NC balloon underexpansion, G – S-IVL inflation, H – final post PCI angiogram

are encouraging [10, 20, 21] This novel device adapted from peripheral interventional techniques [22] seems to be a reasonable alternative to rotational devices. However, convincing data regarding the LM stenosis are missing. Only a few low power studies [23–25] have been conducted so far. Short-term observations in this high-risk group seem to be favorable - the 30-day MACE rate was in the range of 3.2-12.5%. These results are consistent with those observed in our registry. Similar to our results, in all mentioned studies the PCI success rate was 100% and despite high complexity of the lesions, the vast majority of procedures (over 80%) were performed via radial access, which resulted in significant reduction of the access-site complications. Also, none of the typical complications related to rotational devices (slow flow; perforation) appeared in our or other available studies.

Due to the novelty of the Shockwave technology, the present study has some limitations: retrospective nature, lack of a comparator group, and small underpowered sample size. Also, the low prevalence of intravascular imaging and lack of external core lab assessment is an important limitation of the study.

Despite the mentioned limitations, we found some potential advantages of this device in LM stenosis compared to other plaque modification techniques. The S-IVL system is a relatively easy to use balloon-dependent device. Since allowing for use of standard guidewires, it results in a shortened learning curve with subsequent reduction in device failure and complication rates. Moreover, an undeniable advantage of this technology is its ability to be applied in large vessels and its suitability for treatment of previously suboptimal implanted scaffolds [26, 27] and calcified saphenous vein grafts [28]. Moreover, compared to rotational devices, an additional guidewire may be left in site branches during the procedure, which facilitates performing the two-stent-strategy PCI.

On the other hand, some concerns regarding the performance and safety of the S-IVL device cannot be omitted. In tight, severely calcified lesions, the bulky character of a device can preclude system delivery into body lesions. However, recently Rota-lithotripsy – a combination of rotational atherectomy and Shockwave Intravascular Lithotripsy – has been proposed as a bail-out strategy [29–31] for these high-demanding patients and was also applied in our study. Therefore, in most of the cases, the initial NC balloon predilation was sufficient to facilitate the S-IVL passage.

Some data suggest increased platelet activation [32] resulting from the Shockwave therapy. However, the exact effect of S-IVL on thrombogenesis remains unclear.

Conclusions

Coronary calcifications in left main disease are associated with the high complexity of PCI, increased rate of periprocedural complications, and poorer outcomes. The presence of undilatable lesions and resistance to the high-pressure NC balloon inflation is a rare, but highly demanding clinical scenario. Our data suggest that the use of S-IVL could be safe and allow for adequate lesion preparation before stent implantation. Despite encouraging results, future large studies with long-term observation are necessary to evaluate the safety and efficacy of S-IVL in LM stenosis.

Conflict of interest

The authors declare no conflict of interest.

References

- 1. Neumann FJ, Sousa-Uva M, Ahlsson A, et al. Group ESD. 2018 ESC/EACTS Guidelines on myocardial revascularization. Eur Heart J 2018; 40: 87-165.
- 2. Harskamp RE, Park DW. Stenting versus surgery for significant left main disease. Curr Cardiol Rep 2015; 17: 18.
- 3. Mäkikallio T, Holm NR, Lindsay M, et al. Percutaneous coronary angioplasty versus coronary artery bypass grafting in treatment of unprotected left main stenosis (NOBLE): a prospective, randomised, open-label, non-inferiority trial. Lancet 2016; 388: 2743-52.
- 4. Stone GW, Sabik JF, Serruys PW, et al. Everolimus-eluting stents or bypass surgery for left main coronary artery disease. N Engl J Med 2016; 375: 2223-35.
- 5. Onuma Y, Tanimoto S, Ruygrok P, et al. Efficacy of everolimus eluting stent implantation in patients with calcified coronary culprit lesions: two year angiographic and three-year clinical results from the SPIRIT II study. Catheter Cardiovasc Interv 2010; 76: 634-42.
- 6. Perfetti M, Fulgenzi F, Radico F, et al. Calcific lesion preparation for coronary bifurcation stenting. Cardiol J 2019; 26: 429-37.
- 7. Abdel-Wahab M, Toelg R, Byrne RA, et al. High-speed rotational atherectomy versus modified balloons prior to drug-eluting stent implantation in severely calcified coronary lesions: the randomized PREPARE-CALC trial. Circ Cardiovasc Interv 2018; 11: e007415.
- 8. Kassimis G, Didagelos M, De Maria GL, et al. Shockwave intravascular lithotripsy for the treatment of severe vascular calcification. Angiology 2020; 71: 677-88.
- 9. Uren NG, Schwarzacher SP, Metz JA, et al. Predictors and outcomes of stent thrombosis. An intravascular ultrasound registry. Eur Heart J 2002; 23: 124-32.
- 10. Aksoy A, Salazar C, Becher MU, et al. Intravascular lithotripsy in calcified coronary lesions: a prospective, observational, multicenter registry. Circ Cardiovasc Interv 2019; 12: e008154.
- 11. Thygesen K, Alpert JS, Jaffe AS, et al Executive Group on behalf of the Joint European Society of Cardiology (ESC)/American College of Cardiology (ACC)/American Heart Association (AHA)/World Heart Federation (WHF) Task Force for the Universal Definition of Myocardial Infarction. Fourth universal definition of myocardial infarction (2018). Circulation 2018; 138: e618-51.
- 12. Darabian S, Blaha M, Whelton S, et al. Left main calcified lesions as a strong predictor of all-cause death. Circulation 2013; 128: A15181.
- 13. Gupta T, Weinreich M, Greenberg M, et al. Rotational atherectomy: a contemporary appraisal. Interv Cardiol Rev 2019; 14: 182-9.
- 14. Shlofmitz E, Jeremias A, Shlofmitz R, et al. Lesion preparation with orbital atherectomy. Interv Cardiol Rev 2019; 14: 169-173.
- Quillot M, Carrié D, Lhermusier T, et al. Short-and mid-term prognosis of patients undergoing rotational atherectomy in aortoostial coronary lesions in left main or right coronary arteries. J Interv Cardiol 2019; 2019: 9012787.
- 16. lelasi A, Kawamoto H, Latib A, et al. In-hospital and 1-year outcomes of rotational atherectomy and stent implantation in patients with severely calcified unprotected left main narrowings

(from the Multicenter ROTATE Registry). Am J Cardiol 2017; 119: 1331-7.

- 17. Dhillon AS, Narayanan MR, Tun H, et al. In-hospital outcomes of rotational atherectomy in high-risk patients with severely calcified left main coronary artery disease: a single-center experience. J Invasive Cardiol 2019; 31: 101-6.
- 18. Lee MS, Shlofmitz E, Park KW, et al. Orbital atherectomy of severely calcified unprotected left main coronary artery disease: one-year outcomes. J Invasive Cardiol 2018; 30: 270-4.
- Zieliński K, Kołtowski Ł, Kalińczuk Ł, et al. In-hospital outcomes of rotational versus orbital atherectomy during percutaneous coronary intervention: a meta-analysis. Pol Heart J 2019; 77: 846-52.
- Brinton TJ, Ali ZA, Hill JM, et al. Feasibility of shockwave coronary intravascular lithotripsy for the treatment of calcified coronary stenoses: first description. Circulation 2019; 139: 834-6.
- 21. Rola P, Włodarczak A, Kulczycki JJ, et al. Feasibility of the intravascular lithotripsy in coronary artery disease. Short-term outcomes of the Lower-Silesia Shockwave Registry. Pol Heart J 2021; 79: 1133-5.
- 22. Ali ZA, Nef H, Escaned J, et al. Safety and effectiveness of coronary intravascular lithotripsy for treatment of severely calcified coronary stenoses: the disrupt CAD II study. Circ Cardiovasc Interv 2019; 12: e008434.
- 23. Cosgrove CS, Wilson SJ, Bogle R, et al. Intravascular lithotripsy for lesion preparation in patients with calcific distal left main disease. EuroIntervention 2020; 16: 76-9.
- 24. Salazar CH, Gonzalo N, Aksoy A, et al. Feasibility, safety, and efficacy of intravascular lithotripsy in severely calcified left main coronary stenosis. Cardiovasc Interv 2020; 13: 1727-9.
- Quillot M, Carrié D, Lhermusier T, et al. Short-and mid-term prognosis of patients undergoing rotational atherectomy in aortoostial coronary lesions in left main or right coronary arteries. J Interv Cardiol 2019; 2019: 9012787.
- Szolc P, Guzik B, Wiewiórka Ł, et al. Intravascular lithotripsy for the treatment of a heavily calcified recurrent in-stent restenosis in patient with chronic coronary syndrome. Kardiol Pol 2021; 79: 1159-60.
- 27. Januszek R, Bartuś S. Stent underexpansion due to heavy calcification in a patient with recent acute coronary syndrome successfully treated with lithotripsy. Kardiol Pol 2021; 79: 875-6.
- Iwańczyk S, Skorupski W, Klotzka A, et al. Intravascular ultrasound-guided lithotripsy in a calcified saphenous vein graft. Kardiol Pol 2021; 79: 1290-1.
- 29. Włodarczak A, Rola P, Barycki M, et al. Rota-lithotripsy a novel bail-out strategy for calcified coronary lesions in acute coronary syndrome. The first-in-man experience. J Clin Med 2021; 10: 1872.
- 30. Rola P, Włodarczak A, Barycki M, et al. "All hands on deck" rota-lithotripsy – a combination of rotational atherectomy and intravascular lithotripsy (shockwave) with additional use of a Turnpike Gold microcatheter and guide extension as a novel approach for calcified lesions. Adv Interv Cardiol 2021; 17: 214-7.
- Włodarczak A, Kulczycki J, Furtan Ł, et al. Rotational atherectomy and intravascular lithotripsy: two methods versus a single lesion. Kardiol Pol 2021; 79: 712-3.
- 32. Seabaugh KA, Thoresen M, Giguere S. Extracorporeal shockwave therapy increases growth factor release from equine platelet-rich plasma in vitro. Front Vet Sci 2017; 4: 205.