Carotid dosimetry after re-irradiation with ¹³¹Cs permanent implant brachytherapy in recurrent, resected head and neck cancer

Amanda Walsh, BS¹*, Emily Hubley, MSc²*, Laura Doyle, PhD², David Cognetti, MD¹, Joseph Curry, MD¹, Voichita Bar-Ad, MD², Adam Luginbuhl, MD¹

¹Department of Otolaryngology Head and Neck Surgery, Thomas Jefferson University, Philadelphia, PA, USA, ²Department of Radiation Oncology, Thomas Jefferson University, Philadelphia, PA, USA

*Amanda Walsh and Emily Hubley contributed equally to this work.

Abstract

Purpose: Permanent seed implant cesium-131 (¹³¹Cs) brachytherapy provides highly localized radiation for patients with recurrent head and neck cancer (HNC), who may be ineligible for external beam radiation therapy due to a high-risk of toxicity. As carotid blowout is a concern in the setting of re-irradiation, a dose to the carotid artery was examined for ¹³¹Cs brachytherapy implants.

Material and methods: Eleven patients were implanted with ¹³¹Cs adjacent to carotid at the time of resection for recurrent HNC. Vascularized tissue flaps were used in some patients. The carotid artery was contoured on the post-implant brachytherapy treatment plan, and the maximum carotid point dose and minimum carotid-seed distances are reported. The incidence of carotid blowout in the follow-up period was also measured.

Results: The maximum carotid dose was 77 ± 52 Gy (range, 3-158 Gy). The closest seed to the carotid artery was 0.8 ±0.8 cm (range, 0.2-2.6 cm). One patient without a flap experienced carotid blowout, which was attributed to a non-healing wound rather than to high radiation doses.

Conclusions: Carotid artery doses from ¹³¹Cs are reported. Vascularized tissue flaps should be considered when planning ¹³¹Cs brachytherapy.

J Contemp Brachytherapy 2019; 11, 3: 221–226 DOI: https://doi.org/10.5114/jcb.2019.86298

Key words: head and neck cancer, recurrent, brachytherapy, cesium-131, carotid blowout.

Purpose

Locoregional recurrence (LRR) of head and neck cancer (HNC) is a major obstacle to long-term survival in this group of patients. While the introduction of immunotherapy has offered a new treatment modality with promising results for a cohort of patients [1], the standard of care for LRR in previously irradiated patients has traditionally been (whenever feasible) salvage surgery with or without external beam re-irradiation [2,3,4,5]. However, the decision to re-irradiate patients after salvage surgery remains controversial due to limited improvement in overall survival and associated risks of vascular events and osteoradionecrosis [6,7]. An alternative means of re-irradiating these patients is with permanent interstitial low-doserate (LDR) brachytherapy, which involves placement of radioactive seeds directly into the tumor bed at the time of resection, or with high-dose-rate (HDR) brachytherapy, where catheters are placed surgically and remain in

place for a number days for treatment [8,9,10]. Unlike external beam radiation therapy (EBRT), brachytherapy is able to deliver a high-dose of radiation to the target area with relative preservation of normal tissue due to lower photon energy and associated rapid dose falloff [11]. Permanent interstitial brachytherapy is performed at the time of resection, and is advantageous over HDR brachytherapy; the catheters do not remain in place for a number of days and an additional procedure to remove them is not required. Proxcelan cesium-131 (¹³¹Cs) seeds (IsoRay, Richland, WA) have an average photon energy of 30 keV and a relatively short half-life of 9.7 days [12]. Patients treated with ¹³¹Cs have comparable rates of survival to those treated with EBRT, with decreased rates of radiation-associated toxicities [13].

Carotid blowout syndrome (CBS) occurs in approximately 2.6% of patients re-irradiated with EBRT after LRR of HNC, and is fatal in 76% of instances [14]. In patients

Address for correspondence: Adam Luginbuhl, MD, Department of Otolaryngology Head and Neck	Received: 03.01.2019
Surgery, Thomas Jefferson University, 925 Chestnut St. 6th Floor, Philadelphia, PA 19107, USA,	Accepted: 11.06.2019
phone: +1-215-955-6784, 🖻 e-mail: adam.luginbuhl@jefferson.edu; Emily Hubley, MSc, Department	Published: 28.06.2019
of Radiation Oncology, Thomas Jefferson University Hospitals, 111 South 11th St. Philadelphia, PA 19107,	
USA, phone: +1-215-955-4829, ∞ e-mail: emilyhubley1@gmail.com	

re-irradiated with EBRT, there is no significant association between the maximum dose of radiation to the carotid and the risk of CBS [15]. The relationship between dose-volume parameters and risk of CBS in patients treated with permanent interstitial brachytherapy for recurrent HNC is unknown. Radiation dose-volume data for the carotid and CBS incidence data are presented for re-irradiated patients using ¹³¹Cs permanent implant brachytherapy.

Material and methods

We report on a cohort of patients enrolled in a ¹³¹Cs clinical trial approved by an institutional review board studying the safety and efficacy of ¹³¹Cs brachytherapy in the treatment of locoregional recurrent HNC.

Initial diagnosis and treatment

Nine patients were initially diagnosed with biopsyproven squamous cell carcinoma of the head and neck, and two patients (6 and 11) were diagnosed with nasopharyngeal carcinoma. Eight out of these eleven patients underwent surgical resection of the initial tumor and all were treated with EBRT, with an average total prior dose of 68.5 Gy (range, 26-130 Gy). Patient 10 received two prior courses of EBRT: 70 Gy and 60 Gy. Table 1 describes the initial diagnosis, staging, and treatment for each patient.

Surgery and cesium brachytherapy implantation

All patients in this study were a part of a larger clinical trial investigating the benefit of cesium brachytherapy for previously irradiated patients. Inclusion criteria for this trial included a history of previous EBRT with treatment failure, ineligibility for re-irradiation with external beam based on the participating institution's treatment paradigm, and age range 18-90. The average time from completion of previous EBRT to ¹³¹Cs implant was 28 months (range, 2-83 months). Patient 10 underwent two courses of EBRT 194 and 10 months prior to ¹³¹Cs implant. Between 2015 and 2018, these 11 patients underwent salvage surgery with a neck dissection as well as maximal gross resection of the tumor bed and concurrent placement of ¹³¹Cs brachytherapy seeds in the soft tissue of the neck per institutional protocol, as described previously by To et al. [16]. Tumor was adherent to carotid in five out of eleven patients (Table 1). In these patients, the carotid artery was skeletonized. In select cases, vascularized flaps were harvested to bring radiation-naïve tissue to the previously irradiated site and/or facial elements of the flap were placed between the carotid artery and the brachytherapy seeds to limit radiation exposure to the carotid. Table 1 lists the type of flap used for each patient.

Table 1. Demographics ar	nd clinical characteristics of pati	ents

Patient	Age/ gender	Previous diagnosis		Previous	treatment	Time from	Recurrence	Flap	Tumor
		TNM staging	Location	Surgery	EBRT dose (Gy)	EBRT to ¹³¹ Cs (months)			adherent/ non-adherent to carotid
1	58/F	T2/N2b/M0	Tonsil	Yes	60	6	Regional	Posterior digastric flap	Non- adherent
2	68/M	T2/N2c/M0	Supraglottis	Yes	70	40	Regional	None	Adherent
3	69/M	T2/N2a/M0	Nasopharynx	No	70	76	Regional	Pectoralis flap	Adherent
4	48/M	T4/N2c/M0	Oropharynx	No	68	4	Locore- gional	ALT** free flap	Adherent
5	57/M	T4a/N0/M0	Base of tongue	Yes	70	24	Regional	ALT** free flap	Adherent
6	46/F	T1/N3/M0	Nasopharynx	No	70	2	Regional	None	Non- adherent
7	69/F	T2N0M0	Oral cavity oropharynx	Yes	60	16	Regional	Pectoralis flap	Adherent
8	53/F	Tx/N2a/M0	Unknown primary	Yes	26	83	Regional	None	Non- adherent
9	48/F	T3/N2b/M0	Base of tongue	Yes	60	9	Regional	Strap muscle rotational flap	Non- adherent
10	66/M	T3/N2c/M0	Hypopharynx, larynx	Yes	70, 60*	194, 10*	Regional	None	Non- adherent
11	69/M	T3/N2/M0	Nasopharynx	Yes	70	43	Local	Temporo- parietal fascia flap	Non- adherent

*Patient #10 was treated to hypopharynx in 2001 (70 Gy) and larynx in 2016 (60 Gy), **ALT – anterolateral thigh

Dosimetry calculation and uncertainty estimation

Pre-implant dosimetry was performed to estimate the number and air kerma strength of seeds required to deliver the prescribed dose to the estimated resection cavity [17]. All patients received a post-implant computed tomography (CT; slice thickness, 0.7-2.0 mm) on a Philips Brilliance 64 or iCT 256, using O-MAR artifact reduction when available. Post-implant dosimetry was performed by identifying the location of each implanted seed on the post-implant CT using MIM Symphony LDR™ brachytherapy dose calculation software (version 6.7, Cleveland, OH, USA), as seen in Figure 1A [18]. A pointdose model following the American Association of Physicists in Medicine's TG-43 dose calculation formalism was used [19]. Details of the pre- and post-implant dosimetry are described in another publication [17]. Inter-seed attenuation effects were not included in the dose calculation [20]. The ipsilateral carotid or bilateral carotids for patient 10, whose implant was located midline, was identified and contoured on axial slices at least 1 cm above and below the implant on the post-implant CT by the attending radiation oncologist and surgeon. In cases where the carotid was difficult to visualize on post-implant CT, the carotid was contoured on a pre-implant contrast CT or an magnetic resonance imaging (MRI). The pre-implant image was fused to the post-implant CT using rigid image registration in MIM, focusing on the volume in close proximity to the carotid and implant to ensure accuracy of the fusion in the area of interest. The contour was transferred onto the post-implant CT according to the registration. The minimum distance between the carotid and an implanted seed was recorded. Dose-volume parameters including the maximum dose received by 1 mm³ of the carotid over the lifetime of the implant, $D_{max'}$ and the dose to 0.1 cm³, 1 cm³, and 2 cm³ were recorded. To account for high levels of variability in reported D_{max} due to uncertainties in contouring and/or image registrations, the carotid contours were isotropically expanded and contracted by 0.5 mm, and the dose-volume parameters to these structures were recorded. The dose fall-off gradient close to the seeds is extremely steep; for carotids located closer to the seeds, even small variations in the contour will yield marked variability in $\mathrm{D}_{\mathrm{max}}$ values. The dose fall-off from a sample implant is illustrated in Figure 2.

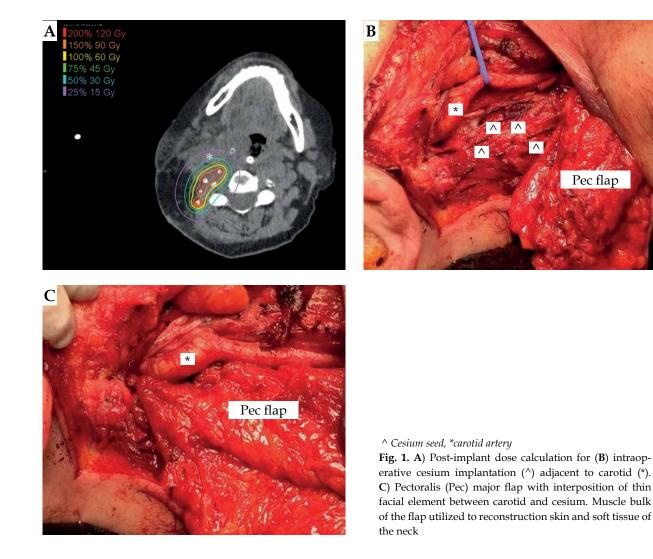

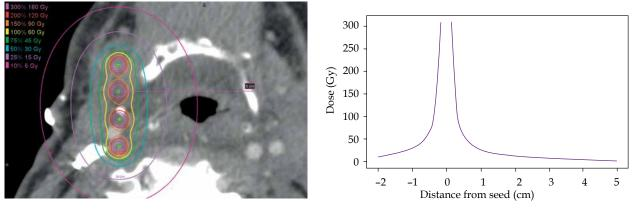

Fig. 2. The dose fall-off from a typical 4-by-3 seed implant of 2.0 U seeds is plotted. The dose gradient is extremely steep close to the seeds

Follow-up and toxicity assessment

Follow-up visits were scheduled every three months in the two-year post-operative period. Patients were assessed at the time of visit for evidence of disease recurrence and radiation toxicity. The primary outcome of CBS was assessed retrospectively.

Statistical methods

The mean and standard deviation of the prescribed dose, seed activity, and minimum seed-carotid distance are reported to describe the implant characteristics of the cohort. The mean, standard deviation, and range of the following dose-volume parameters are reported: $D_{max'}$ 0.1 cm³, 1 cm³, and 2 cm³. All evaluable patients were included in the study and we present the following case series without power calculation.

Results

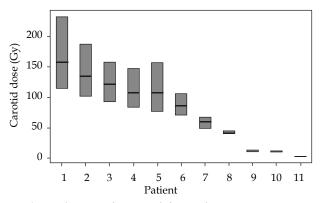

The average 131 Cs dose was 57±5.7 Gy (range, 40-60 Gy) prescribed to 5 mm perpendicular from the center of the

Fig. 3. The center bar in each box is the maximum point dose to the carotid, D_{max} . The upper and lower extends of the boxes are the D_{max} values to the structures obtained by expanding and contracting the carotid isotropically by 0.5 mm. Expansion and contraction yields a much larger deviation in dose in the high dose region due to the steep dose gradient close to the seeds

implant plane. The implanted seed activity was 2.3 ±0.4 U (range, 1.7-3.0 U). The average distance of the seed closest to the carotid artery was 0.8 ±0.8 cm (range, 0.2-2.6 cm), and the average maximum point dose, D_{max} , to the carotid was 77 ±52 Gy (range, 3-158 Gy). The doses to 0.1 cm³, 1 cm³, and 2 cm³ were 39±23 Gy (range, 2-78 Gy), 19±10 Gy (range, 0-36 Gy), and 12±8 Gy (range, 0-27 Gy), respectively. This value corresponds to 135% of the average prescription dose. The carotid dosimetry and uncertainty results are presented in Figure 3. Details of the seed implants are presented in Table 2.

Only one patient in the series (patient 10) experienced CBS eight months after implant. In this patient, the closest ¹³¹Cs seed was located 1.5 cm from the ipsilateral carotid artery and the D_{max} to the carotid was low (12 Gy, 20% of the prescription dose). This patient had received two previous courses of EBRT and also elected not to undergo flap coverage of the ¹³¹Cs implant. Over the course of six months, wound breakdown occurred in this patient. The soft tissue of the neck proceeded to regress despite local wound care, including vacuum placement and wet to dry dressing changes. The patient refused further surgical intervention. Ultimately, the soft tissue receded over six months, leaving the carotid artery exposed. CBS in this patient was therefore attributed not to the relatively low-dose of radiation from the ¹³¹Cs seeds, but rather to wound breakdown.

Discussion

These results demonstrate that small volumes (1 mm³) of the carotid artery can safely be exposed to relatively high doses of radiation from ¹³¹Cs permanent brachytherapy. Although our case series was small (n = 11), the radiation dose and the distance between implanted seeds and the carotid artery demonstrate a safe toxicity profile with a wide variety of D_{max}. Prior studies have shown that in patients re-irradiated with EBRT, the rate of CBS was approximately 2.6% [14]. As we look at the efficacy of various techniques of re-irradiation in this difficult cohort of patients, we need to account for safety.

The accuracy of the reported carotid doses depends on the correctness of post-implant dosimetry plan as well as the user's ability to identify and contour the carotid

Table 2. Dosimetric properties for each patient implant including number and activity of implanted seeds, prescribed dose, minimum seed-carotid distance, and the doses to 1 mm^3 (D_{max}), 0.1 cm^2 , 1 cm^2 , and 2 cm^2 of the carotid artery. For the dose-volume parameters, the specified number is the estimated dose to the carotid contour, and the numbers in parentheses are the doses to the contracted and expanded carotid contours

Patient	¹³¹ Cs prescribed dose (Gy)	Seed activity (U)	Number of seeds implant- ed	Minimum seed- carotid distance (cm)	Carotid D _{max} (1 mm³) (Gy)	Carotid D _{0.1 cc} (Gy)	Carotid D _{1 cc} (Gy)	Carotid D _{2 cc} (Gy)	Artery involved	Follow- up time (months)
1	60	3.0	5	0.2	158 (116-232)	57 (50-65)	22 (17-26)	11 (4-16)	Internal	14
2	60	2.33	15	0.2	135 (102-187)	78 (69-88)	12 (5-29)	3 (0-8)	Common + internal	37
3	60	2.4	12	0.3	122 (93-158)	56 (50-65)	28 (25-31)	20 (17-22)	Internal	26
4	40	2.2	17	0.3	108 (85-147)	58 (51-66)	36 (32-40)	27 (18-32)	Common + internal	21
5	60	2.5	9	0.3	108 (77-157)	37 (24-45)	3 (0-10)	0 (0-2)	Common + internal	8
6	60	2.0	16	0.4	86 (71-106)	53 (46-62)	25 (14-29)	8 (0-19)	Common + internal + external	3
7	60	2.1	18	0.5	60 (49-67)	41 (36-46)	24 (21-27)	18 (10-21)	Common + external	19
8	53.8	1.7	20	0.7	42 (40-45)	34 (31-36)	22 (18-26)	15 (8-19)	Internal	26
9	57	2.7	8	1.6	12 (11-13)	11 (10-11)	7 (5-8)	4 (2-6)	Common	12
10	60	1.8	38	1.5	12 (11-12)	10 (9-11)	7 (6-7)	4 (2-6)	Common + internal	CBS at 8 months
11	57	2.7	6	2.6	3 (3-3)	2 (2-2)	0 (0-0)	0 (0-0)	Internal	11
Mean	57	2.3	15	0.8	77 (60-103)	39 (34-45)	19 (16-23)	12 (9-15)		
Standard deviation	6	0.4	9	0.8	52	23	10	8		

artery. The post-implant dosimetry plan is created by manually identifying the center of each implant seed on an artifact-reduction CT scan; accuracy is limited by the slice thickness in the CT and can be challenging due to streaking artifacts caused by high-density surgical clips and drains. There is also uncertainty in contouring the carotid due to limited resolution of the CT, image artifacts, and poor contrast between the carotid and surrounding tissues. Uncertainty and resulting intra- and inter-observer variability of delineation of structures in the head and neck region is not unique to ¹³¹Cs brachytherapy and has been previously reported [21]. In cases where the carotid is close to the seeds, the dose gradients are extremely steep, and even a very subtle change (0.5 mm) to the contour boundary can result in dosimetric differences of 47% of D_{max}. The dramatic dose gradients close to the seeds are illustrated in Figure 2. Maximum carotid doses are presented in Table 2 as a stated dose and then a range of doses resulting from expanding and contracting the carotid contour by 0.5 mm, in order to present a more realistic range of possible doses accounting for uncertainty in carotid contouring. Patients with seeds closer to the carotid exhibit larger dose uncertainty ranges because the dose gradient is steeper close to the seeds.

Contouring the carotid artery was performed based solely on the post-implant CT for nine of 11 patients. For two patients, the carotids were contoured on the pre-implant scan, and transferred to the post-implant scan based on the image registration. For both cases, the contours were adjusted minimally to align with calcifications in the vessels visible in the post-implant scan.

It is our opinion that the use of non-irradiated vascularized tissue should be considered when planning surgical implantation of ¹³¹Cs. Placing a 5 mm portion of fascia between seeds and vessels can control the radiation dose to the carotid or other organs at risk. Furthermore, the use of radiation-naïve tissue can promote wound closure and prevent catastrophic wound breakdown. As presented in patient 10, wound breakdown led to inadequate coverage of the carotids over six months resulting in carotid artery blowout. The carotid artery of this patient was exposed to markedly less radiation than the carotids of the patients who did not experience CBS. It was a delayed secondary sequela.

Conclusions

Small volumes of the carotid artery were exposed to relatively high doses during re-irradiation of recurrent HNC using ¹³¹Cs permanent implant brachytherapy. One patient in our series who did not receive a flap, experienced a carotid blowout. The use of flap coverage should be considered on a case-by-case basis to bring radiation-naïve tissue to the site, promote wound healing, and limit radiation dose to surrounding critical structures.

Disclosure

Authors report no conflict of interest.

References

- Ferris RL, Blumenschein G, Fayette J et al. Nivolumab for recurrent squamous-cell carcinoma of the head and neck. N Engl J Med 2016; 375: 1856-1867.
- Wong LY, Wei WI, Lam LK, Yuen APW. Salvage of recurrent head and neck squamous cell carcinoma after primary curative surgery. *Head Neck* 2003; 25: 953-959.
- 3. Richey LM, Shores CG, George J et al. The effectiveness of salvage surgery after the failure of primary concomitant chemoradiation in head and neck cancer. *Otolaryngol Head Neck Surg* 2007; 136: 98-103.
- Agra IMG, Carvalho AL, Ulbrich FS et al. Prognostic factors in salvage surgery for recurrent oral and oropharyngeal cancer. *Head Neck* 2006; 28: 107-113.
- Jayaram SC, Muzaffar SJ, Ahmed I et al. Efficacy, outcomes, and complication rates of different surgical and nonsurgical treatment modalities for recurrent/residual oropharyngeal carcinoma: A systematic review and meta-analysis. *Head Neck* 2016; 38: 1855-1861.
- Hoebers F, Heemsbergen W, Moor S et al. Reirradiation for head-and-neck cancer: delicate balance between effectiveness and toxicity. Int J Radiat Oncol Biol Phys 2011; 81: e111-118.
- McDonald MW, Lawson J, Garg MK et al. ACR appropriateness criteria retreatment of recurrent head and neck cancer after prior definitive radiation expert panel on radiation oncology-head and neck cancer. *Int J Radiat Oncol Biol Phys* 2011; 80: 1292-1298.
- Jiang P, Wang J, Ran W et al. Five-year outcome of ultrasound-guided interstitial permanent 125I seeds implantation for local head and neck recurrent tumors: a single center retrospective study. *J Contemp Brachytherapy* 2019; 11: 28-34.
- Bhalavat R, Pareek V, Chandra M et al. High-dose rate interstitial brachytherapy in recurrent head and neck cancer: an effective salvage option. *J Contemp Brachytherapy* 2018; 10: 425-430.
- 10. Rodin J, Bar-Ad VB, Cognetti D et al. A systematic review of treating recurrent head and neck cancer: a reintroduction of brachytherapy with or without surgery. *J Contemp Brachytherapy* 2018; 10: 454-462.
- 11. Bollet MAA, Lapeyre M, Marchal C et al. Cervical lymph node relapses of head-and-neck squamous cell carcinoma: is brachytherapy a therapeutic option? *Int J Radiat Oncol Biol Phys* 2001; 51: 1305-1312.
- Murphy MK, Piper RK, Greenwood LR et al. Evaluation of the new cesium-131 seed for use in low-energy x-ray brachytherapy. *Med Phys* 2004; 31: 1529-1538.

- Pham A, Arora S, Wernicke AG et al. Cesium-131 brachytherapy in high risk and recurrent head and neck cancers: first report of long-term outcomes. *J Contemp Brachytherapy* 2015; 7: 445-452.
- McDonald MW, Moore MG, Johnstone PAS. Risk of carotid blowout after reirradiation of the head and neck: a systematic review. *Int J Radiat Oncol Biol Phys* 2012; 82: 1083-1089.
- 15. Gebhardt BJ, Vargo JA, Ling D et al. Carotid dosimetry and the risk of carotid blowout syndrome after reirradiation with head and neck stereotactic body radiation therapy. *Int J Radiat Oncol Biol Phys* 2018; 101: 195-200.
- 16. To DT, Harrison AS, Luginbuhl A et al. Single institution implementation of Cs-131 interstitial brachytherapy for previously irradiated patients with resectable recurrent head and neck carcinoma. *Brachytherapy* 2016; 15: S166.
- Hubley E, Trager M, Bar-Ad V et al. A nomogram to determine required seed air kerma strength in planar Cesium-131 premanent seed implant brachytherapy. J Contemp Brachytherapy 2019; 11: 91-98.
- Hardin MT, To DT, Yu Y et al. Commissioning of the MIM Symphony low dose rate brachytherapy planning system for the treatment of head and neck cancers. *Brachytherapy* 2016; 15: S66-S67.
- Nath R, Anderson LL, Luxton G et al. Dosimetry of interstitial brachytherapy sources: recommendations of the AAPM Radiation Therapy Committee Task Group No. 43. American Association of Physicists in Medicine. *Med Phys* 1995; 22: 209-234.
- Safigholi H, Sardari D, Karimi Jashni S et al. An analytical model to determine interseed attenuation effect in low-doserate brachytherapy. J Appl Clin Med Phys 2013; 14: 4226.
- Brouwer CL, Steenbakkers RJHM, Bourhis J et al. CT-based delineation of organs at risk in the head and neck region: DA-HANCA, EORTC, GORTEC, HKNPCSG, NCIC CTG, NCRI, NRG Oncology and TROG consensus guidelines. *Radiother* Oncol 2015; 117: 83-90.