Clinicopathologic assessment of secondary syphilis avoids misdiagnosis: results of comprehensive evaluation of 114 cases

Wei Zhao¹, Hao Luo², Mingyuan Xu³, Lin Zhu¹, Rui-rui Peng¹, Haikong Lu¹, Tengfei Qi¹, Juan Wu¹, Yeqiang Liu³, Pingyu Zhou¹

Adv Dermatol Allergol 2024; XLI (1): 91–99 DOI: https://doi.org/10.5114/ada.2023.135755

Abstract

Introduction: Secondary syphilis is well-known for its protean cutaneous manifestations and therefore very easy to be misdiagnosed.

Aim: The current study was to observe the frequency of histopathological features characterizing secondary syphilis, and summarize the diseases most likely to be misdiagnosed.

Material and methods: In this study a total of 129 pathological specimens from 114 patients with biopsy-proven secondary syphilis were retrospectively analysed and categorized according to clinicopathologic characteristics. The frequency of histopathological features characterizing secondary syphilis were analysed by comparison with clinical features.

Results: We found that in a single sample there is at least one feature or at most 13 features exist concurrently, and most demonstrated between 5 and 9 diagnostic features. Plasma cells (97.6% overall vs. $94.0\% \le 6$ features), endothelial swelling (86.8% vs. 74.0%), epidermis hyperplasia (73.6% vs. 62.0%) especially irregular acanthosis, lymphocytes infiltration (71.3% vs. 52.0%) and interstitial patterns (69% vs. 72.0%) were the most common findings in all cases as well as in cases with ≤ 6 features. Granulomatous inflammation is an uncommon histopathologic pattern in secondary syphilis (12.4%). The rash morphologies of our biopsies mainly manifesting as macules and maculopapules were more likely to have 6 or fewer features, which were not only easily misdiagnosed for pityriasis rosea, tinea and erythema multiforme, but also mostly taken from the trunk and genitalia. Atypical morphologies can be combined with plasma cell infiltration and T. pallidum immunohistochemical stain to confirm the diagnosis. **Conclusions**: In this study plasma cells from superficial and deep perivascular distribution to nodular infiltration were a crucial clue for diagnosis of secondary syphilis.

Key words: secondary syphilis, histopathology, plasma cells, endothelial swelling, misdiagnosis.

Introduction

Syphilis is one of sexually transmitted diseases caused by the Treponema pallidum bacteria [1, 2]. Secondary syphilis is the most common clinical form of syphilis and is more common in women [3]. Secondary syphilis which is referred to as "the great imitator" due to its numerous clinical manifestations including mucocutaneous and visceral infection with systemic dissemination of treponema pallidum, re-emerged worldwide in the last decade [4]. Accordingly, the vast spectrum of its cutaneous manifestations is rising worldwide too, along

with the presentation of atypical forms, especially among patients with HIV infection [5, 6]. If left untreated, most skin lesions can spontaneously resolve, and secondary syphilis tends to progress to a latent stage. But clinical manifestations can recur for up to 5 years, leading to confusion with other inflammatory dermatoses [7, 8], such as psoriasis, drug eruption, rubella, infectious mononucleosis, erythema multiforme, pityriasis or fungal infection etc., especially pityriasis rosea. Secondary syphilis can also develop into neurosyphilis even after treatment. So early and accurate diagnosis of secondary syphilis is critical [9]. T. pallidum has always been chal-

Address for correspondence: Pingyu Zhou, Department of Sexually Transmitted Disease Institute, Shanghai Skin Disease Hospital, Tongji University, Shanghai 200050, China, e-mail: zpyls@yahoo.com; Yeqiang Liu, Department of Dermatopathology, Shanghai Skin Disease Hospital, Tongji University, Shanghai 200443, China

Received: 17.12.2023, accepted: 13.01.2024, online publication: 28.02.2024.

This is an Open Access article distributed under the terms of the Creative Commons Attribution-NonCommercial-ShareAlike 4.0 International (CC BY-NC-SA 4.0). License (http://creativecommons.org/licenses/by-nc-sa/4.0/)

¹Department of Sexually Transmitted Disease Institute, Shanghai Skin Disease Hospital, Shanghai, China

²Department of Dermatology, Shanghai Skin Disease Hospital, Shanghai, China

³Department of Pathology, Shanghai Skin Disease Hospital, Shanghai, China

lenging to study because of its temperature sensitivity and fragility, which makes continuous inoculation and proliferation difficult. Serological examination (including nontreponemal and treponemal antibody tests) remains the mainstay of diagnosis of syphilis. However, false-negative laboratory tests may hinder the prompt diagnosis of syphilis due to the prozone phenomenon, especially more common in HIV-infected patients [10, 11]. Since the protean clinical characteristics are coupled with inconsistently reliable serologic tests, a pathological biopsy is essential and deserved to be performed for diagnosis of secondary syphilis [9, 12].

The histopathologic appearance of the great imitator also exhibits a wide spectrum, from epidermal changes and interface dermatitis to inflammatory granuloma in the dermis relevant to clinical features. But these findings are nonspecific and not always present simultaneously.

Aim

Thus, in our retrospective study, we sought to assess and determine the frequency of histopathological features characterizing secondary syphilis in skin biopsies from patients who had serologic evidence of syphilis, which features were the most common of the specimens, and to summarize the reason of misdiagnosis by comparison with clinical features.

Material and methods

A total of 129 pathological specimens from 114 patients were reviewed, with biopsy-proven secondary syphilis diagnosed between May 2010 and May 202 in Shanghai Skin Disease Hospital. All patients had sero-

Table 1. Number of histopathological features present for diagnosis. Total specimens = 129

Case, n (%)
1 (0.8)
2 (1.6)
3 (2.3)
7 (5.4)
18 (13.9)
19 (14.7)
22 (17.0)
25 (19.4)
17 (13.2)
7 (5.4)
5 (3.9)
2 (1.6)
1 (0.8)

logic evidence of syphilis after skin biopsy, and ultimately serology combined with pathological and clinical characteristics were made for confirming the diagnosis.

Paraffin sections of the skin biopsy were stained with hematoxylin-eosin (HE), and the lesions were further examined under a microscope. The specimens were categorized as having or lacking the following histologic features: focal parakeratosis, epidermis hyperplasia (irregular/psoriasiform acanthosis or pseudoepitheliomatous hyperplasia), elongated rete ridges, neutrophils in epidermis, keratinocyte apoptosis, dermal papilla oedema, dermal vasodilatation, endothelial swelling, vacuolar, lichenoid, and/or interstitial patterns of inflammation, inflammatory granuloma in the dermis, lymphocytes, plasma cells, and immunohistochemical stains, if performed.

Clinical characteristics gathered included gender, age, rash morphology, site of biopsy, prebiopsy misdiagnosis and HIV status.

And then the specimens were subcategorized by the number of the above histologic features and rash morphology.

Statistical analysis

For statistical analysis SPSS software (version 21) was used after completing raw data on Excel from Office software.

Results

In the survey, 129 pathological specimens were collected and analysed. In a single sample, it could be observed that at least one feature or at most 13 features exist concurrently (Table 1). Thereinto, of the 15 HIV-positive patients, 11 (77.3%) cases had 7 or more features. According to the number of pathological features, another group of specimens with \leq 6 features was listed. As noted in Table 2, plasma cells, endothelial swelling, epidermis hyperplasia especially irregular acanthosis, and lymphocytes infiltration were the most common findings overall (Figures 1 A-E), although all studied characteristics (Figures 1) had different proportions. Interstitial patterns of inflammation (Figure 1 F) and dermal vasodilatation (Figure 1 B) were relatively common in secondary syphilis. Inflammatory granuloma (Figure 1 K) was relatively rare.

In cases with 6 or fewer features, plasma cells, endothelial swelling, interstitial patterns of inflammation, epidermis hyperplasia were the most common findings, as noted in Table 2. Notably, interstitial patterns of inflammation occurred more frequently in cases with \leq 6 features than in all cases. The rash morphologies were mainly manifested as macules, maculopapules, plaques and papules with or without scales. Especially in cases with \leq 6 features, macular and maculopapular rashes accounted for a large proportion, as noted in Table 3. While other rashes demonstrated atypical morphologies

 Table 2. Frequency of histopathological features

Total specimens	n = 129 n (%)	Macules and maculopapules	Plaque	Papule	Ulcer	Nodule	Cyst	Pustular	Cases with <pre></pre> <pre>< 6 features</pre>
		N = 42 n (%)	N = 42 n (%)	N = 26 n (%)	N = 6 n (%)	N = 6 n (%)	N = 4 n (%)	N = 3 n (%)	N = 50 n (%)
Feature:		ı	ı	ı	I	ı	ı	ı	1
Plasma cells	126 (97.6)	40 (95.2)	41 (97.6)	26 (100)	6 (100)	6 (100)	4 (100)	3 (100)	47 (94.0)
Endothelial swelling	112 (86.8)	32 (76.2)	36 (85.7)	25 (96.1)	6 (100)	6 (100)	4 (100)	3 (100)	37 (74.0)
Epidermis hyperplasia:	95 (73.6)	25 (59.5)	39 (92.8)	21 (80.7)	2 (33.3)	3 (50.0)	2 (50.0)	3 (100)	31 (62.0)
Irregular acanthosis	50	15	21	11		0		1	16
Psoriasiform acanthosis	30	6	7	10	0	2	0	2	12
Pseudoepitheliomatous hyperplasia	15	1	11	0	1	1	1	0	8
Lymphocytes with ample cytoplasm	92 (71.3)	27 (64.3)	27 (64.3)	23 (88.4)	5 (83.3)	4 (66.6)	4 (100)	2 (66.6)	26 (52.0)
Interstitial patterns of inflammation	(0.69) 68	31 (73.8)	27 (64.3)	17 (65.4)	5 (83.3)	4 (66.6)	3 (75.0)	2 (66.6)	36 (72.0)
Dermal vasodilatation	88 (68.2)	16 (38.1)	31 (73.8)	24 (92.3)	6 (100)	5 (83.3)	3 (75.0)	3 (100)	20 (40.0)
Focal parakeratosis	68 (52.7)	11 (26.2)	23 (54.7)	18 (69.2)	6 (100)	4 (66.6)	3 (75.0)	3 (100)	7 (14.0)
Elongated rete ridges	64 (49.6)	11 (26.2)	31 (73.8)	14 (53.8)	2 (33.3)	2 (33.3)	2 (50.0)	2 (66.6)	14 (28.0)
Neutrophils in epidermis	58 (44.9)	8 (19.0)	19 (45.2)	17 (65.4)	6 (100)	4 (66.6)	2 (50.0)	2 (66.6)	5 (10.0)
Interface dermatitis:	47 (36.4)	11 (26.2)	9 (21.4)	17 (65.4)	2 (33.3)	5 (83.3)	2 (50.0)	1 (33.3)	9 (18.0)
Vacuolar pattern	32	5	5	13	2	4	2	1	4
Lichenoid pattern	15	9	4	4	0	1	0	0	2
Keratinocyte apoptosis	42 (32.6)	9 (21.4)	14 (33.3)	7 (26.9)	5 (83.3)	5 (83.3)	2 (50.0)	(0) 0	8 (16.0)
Inflammatory granuloma in the dermis	16 (12.4)	2 (4.7)	4 (9.5)	1 (3.8)	4 (66.6)	1 (16.6)	4 (100)	(0) 0	2 (4.0)
Dermal papilla oedema	16 (12.4)	1 (2.3)	7 (1.6)	4 (15.4)	1 (16.6)	1 (16.6)	1 (25.0)	1 (33.3)	4 (8.0)

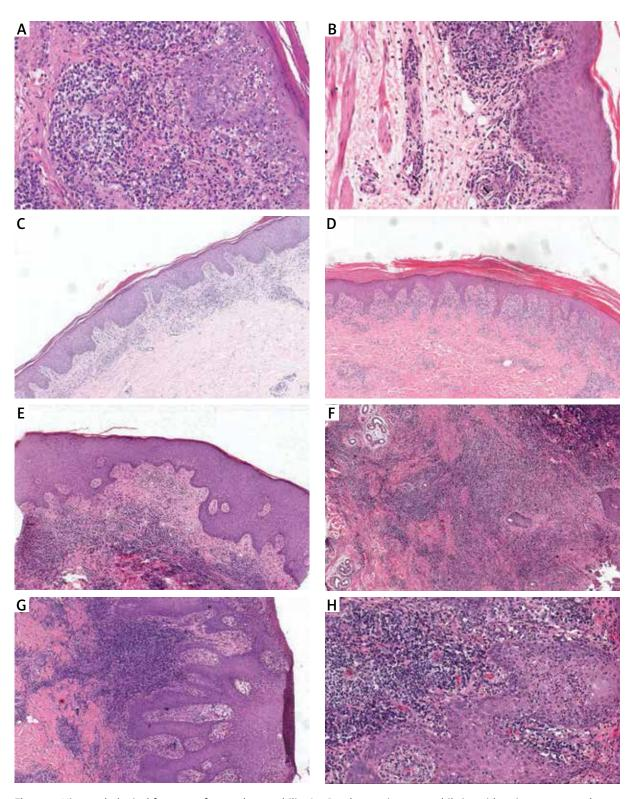

Figure 1. Histopathological features of secondary syphilis. A – Parakeratosis; neutrophils in epidermis; numerous plasma cells with vacuolar pattern (H&E, magnification $\times 200$). B – Endothelial swelling (H&E, magnification $\times 200$). C – Psoriasiform acanthosis (H&E, magnification $\times 60$). D – Irregular acanthosis (H&E, magnification $\times 60$). E – Pseudoepitheliomatous hyperplasia (H&E, magnification $\times 50$). F – Interstitial patterns of inflammation (H&E, magnification $\times 50$). G – Elongated rete ridges (H&E, magnification $\times 70$). H – Neutrophils in epidermis; vacuolar pattern; lymphocytes; plasma cells (H&E, magnification $\times 100$)

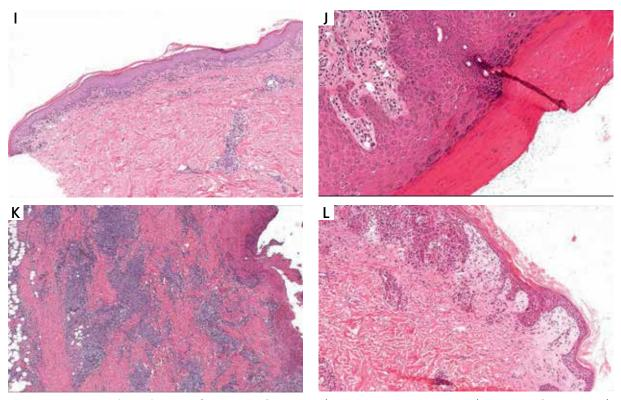

Figure 1. Cont. I – Lichenoid pattern (H&E, magnification ×40). J – Keratinocyte apoptosis (H&E, magnification ×100). K – Inflammatory granuloma in the dermis (H&E, magnification ×30). L – Dermal papilla oedema (H&E, magnification ×100)

Table 3. Demographic features

Feature	All cases (n = 114)	Cases with \leq 6 features ($n = 45$)
Age [year] mean (range)	46 (14–76)	45 (14–76)
Gender:		
Male	88 (77.2%)	33 (73.3%)
	26 (22.8%)	12 (26.7%)
Features	Specimens (n = 129), n (%)	Specimens (n = 50), n (%)
Biopsy location:		
Trunk	38 (29.5)	18 (36.0)
Genitalia (penis and foreskin)	27 (20.9)	14 (28.0)
Crissum	19 (14.7)	5 (10.0)
Lower extremity	13 (10.1)	4 (8.0)
Scrotum	13 (10.1)	4 (8.0)
Palm and plantar	10 (7.8)	3 (6.0)
Upper extremity	7 (5.4)	1 (2.0)
Face	2 (1.6)	1 (2.0)
Rash morphology:		
Macules and maculopapules	42 (32.6)	33 (66.0)
Plaque	42 (32.6)	13 (26.0)
Papule	26 (20.1)	2 (4.0)
Ulcer	6 (4.7)	0 (0.0)
Nodule	6 (4.7)	1 (2.0)
Cyst	4 (3.1)	1 (2.0)
Pustular	3 (2.3)	0 (0.0)

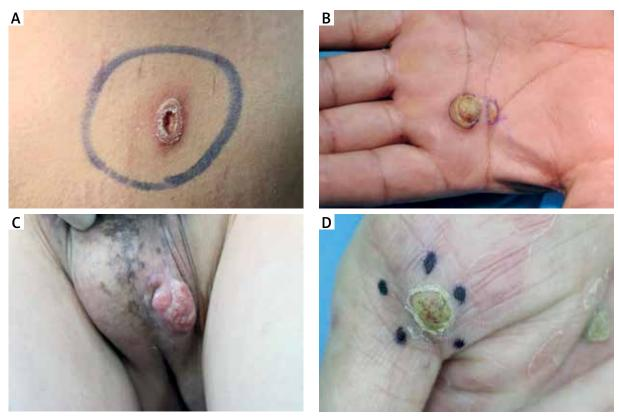

Figure 2. Atypical rash morphologies: A – ulcer, B – nodule, C – cyst, D – pustular

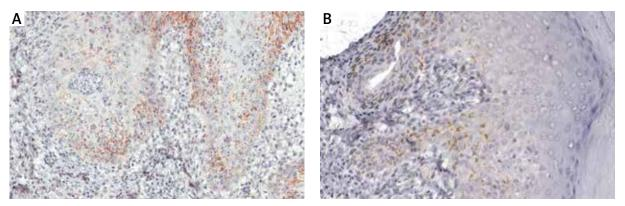

Figure 3. Immunohistochemical stain: T. pallidum was detected at the dermal-epidermal junction, in lower layers of epidermis with an intercellular distribution (A – magnification ×200), partially accompanied by perivascular distribution (B – magnification ×200)

including ulcer, nodule, cyst and pustular (Figures 2 A–D), which might be misdiagnosed clinically if not combined with the pathological characteristics of plasma cells (frequency: 100%) and endothelial cell swelling (frequency: 100%) (Table 2). In addition, the treponema pallidum immunohistochemical stain (Figures 3 A, B) was performed on 27 specimens, 20 of which were positive.

The clinical features and preliminary diagnosis before biopsy are listed in Tables 3 and 4 respectively.

Discussion

Studies have found that the prevalence of syphilis was increasing from 2012 to 2016 [13–15], and there is a continuous increasing trend. Importantly, the proportions of HIV co-infection have been reported to be as high as 25% [16]. In the era of the HIV epidemic, syphilis infection has become a contributing factor to increase the risk of HIV transmission by up to nine fold [4]. This amazing recovery underscores the need for clinicians to

Table 4. Preliminary diagnosis before biopsy

Diagnosis	All specimens (n = 129), n (%)	Specimens with \leq 6 features ($n = 50$), $n (\%)$
Syphilis	78 (60.5)	31 (62.0)
Psoriasis	7 (5.4)	2 (4.0)
Pityriasis rosea	5 (3.9)	3 (6.0)
Tinea	4 (3.1)	2 (4.0)
Condyloma acuminatum	4 (3.1)	1 (2.0)
Erythema multiforme	3 (2.3)	2 (4.0)
Lichen planus	3 (2.3)	1 (2.0)
Granuloma annulare	3 (2.3)	1 (2.0)
Sweet's syndrome	2 (1.5)	
Verruca vulgaris	2 (1.5)	
Urticaria	2 (1.5)	1 (2.0)
Extramammary Paget's disease	2 (1.5)	
Eczema	2 (1.5)	1 (2.0)
Infectious granuloma	2 (1.5)	1 (2.0)
Pyogenic granuloma	1 (0.8)	
Lupus erythematosus	1 (0.8)	
Squamous cell carcinoma	1 (0.8)	
Scabies	1 (0.8)	
Keratoacanthoma	1 (0.8)	1 (2.0)
Keloid	1 (0.8)	1 (2.0)
Genital herpes	1 (0.8)	1 (2.0)
Folliculitis	1 (0.8)	
Drug eruption	1 (0.8)	1 (2.0)
Bowen disease	1 (0.8)	-

be familiar with the myriad of clinical manifestations of syphilis, especially those in its secondary phase. Approximately 25% of untreated syphilis individuals will progress to the secondary form [17], of which about 30% of cases may exhibit atypical eruptions, particularly with HIV infection due to immune dysregulation [18]. The rash of secondary syphilis can be widespread or partial, manifesting as macules, plagues, pustules, papules or scalv: and might mimic other skin diseases including pityriasis rosea, psoriasis, and drug eruptions, etc. Without treatment the lesions of secondary syphilis can disappear spontaneously, taking weeks or months. Moreover, secondary syphilis might progress to the late stage, which can lead to irreversible neurological or cardiovascular complications, blindness and death. The sustained culture of T. pallidum is difficult and usually used only in research. In addition, syphilis serological testing may not be reliable on account of the prozone phenomenon [19, 20]. Nowadays, secondary syphilis still remains a major challenge and a complex diagnosis for the dermatologist and the dermatopathologist alike. Seeking more diagnostic clues for secondary syphilis is necessary. While secondary syphilis is easily misdiagnosed, histo-

pathological features can distinguish secondary syphilis from its mimickers. Previous studies have confirmed that the histopathologic manifestation of secondary syphilis was just as varied as the clinical manifestation [21, 22].

Our patients' histology revealed that at least one feature or at most 13 features exist in a single biopsy specimen. Most of our cases demonstrated between 5 and 9 diagnostic features. Plasma cells infiltration in the dermis was the most common presentation in 97.6% of all specimens varying from less to numerous in number. And we found it generally tended to have superficial and deep perivascular distribution with or without the lymphocytes, but showing nodular infiltration to form inflammatory granuloma in the minority of cases. The proportion of plasma cells infiltration is apparently higher than in the other two recent studies, by Xiao Ke Liu (86.4%)[23] and by Flamm et al. (70%) [24] separately. The same is true in cases with 6 or fewer features. We still think that this particular feature plays a crucial role for differentiating secondary syphilis from other clinicopathological mimickers, perhaps due to robust cellular and humoral immune responses present in an individual with secondary syphilis.

In addition to plasma cells, endothelial swelling often with dermal vasodilatation, epidermis hyperplasia especially irregular acanthosis, lymphocytes infiltration and interstitial patterns also were the most common findings in all cases as well as in cases with ≤ 6 features. Although endothelial swelling not completely sensitive or specific for syphilis, is present commonly enough in spirochete associated dermatoses to help the pathologist in identifying an atypical infiltrate associated with syphilis in the setting of increased numbers of plasma cells. However, the molecular mechanisms supporting endothelium damage of syphilis have remained undefined. Notably, interstitial patterns of inflammation occurred more frequently in cases with ≤ 6 features than in all cases (72.0% vs. 69.0%), in contrast to the study by Liu et al. [23] (12% vs. 13.6%). The frequencies of keratinocyte apoptosis that is most observed in primary stage lesions and interface dermatitis that is observed more frequently in all cases than in cases with ≤ 6 features were inferior to the other two recent studies mentioned above. Showing once again that plasma cells play the most dominant role, but when there is a lack of the typical clinicopathological feature, the combination of these features can increase the diagnostic clues of secondary syphilis. Granulomatous inflammation is an uncommon histopathologic pattern in secondary syphilis (12.4%), and may be seen in cases as an evolutionary histopathologic change in older lesions of secondary syphilis of varied initial clinical presentation.

Various lesions can exist in 1 patient simultaneously. The rash morphologies of our biopsies mainly manifesting as macules and maculopapules were more likely to have 6 or fewer features, which were not only easily misdiagnosed for pityriasis rosea, tinea and erythema multiforme, but also mostly taken from the trunk and genitalia. Lesions characterized by papules and plaques with or without scales are easily misdiagnosed as psoriasis or condyloma acuminatum clinically, but can be distinguished thanks to significant pathological characteristics. While other rashes demonstrated atypical morphologies including ulcer, nodule, cyst and pustular, which might be misdiagnosed clinically if not combined with the pathological characteristics of plasma cells and endothelial cell swelling. And if feasible, T. pallidum immunohistochemical stain can be done to further confirm the diagnosis. The presence of T. pallidum was detected mostly at the dermal-epidermal junction, mostly in lower layers of epidermis with an intercellular distribution, partially accompanied by perivascular distribution.

When conducting clinical parameter analysis, we concluded that there was no obvious dissimilitude about age and gender distribution as well as diagnosis of syphilis between cases with \leq 6 features and all cases. In addition, males who tended to be more sexually active still were the majority.

Early accurate diagnosis and timely therapy of secondary syphilis is vitally important for avoiding the morbidity associated with advanced disease. On the basis of seeking more clinical and pathological clues for the diagnosis of secondary syphilis, we can apply these clues to artificial intelligence. Dermatology is a discipline that relies on morphological features. With the continuous development of image technology and digital technology, artificial intelligence is more used in the collection and analysis of digital skin images, discovering internal laws from massive skin image data, assisting clinicians in providing diagnosis and treatment plans for patients, and improving diagnosis accuracy and efficiency. The use of artificial intelligence to assist in the diagnosis of secondary syphilis has long precedents [25, 26]. Therefore, it may be a new method to assist dermatologists in the diagnosis of secondary syphilis by using artificial intelligence to identify histological pictures [27, 28]. Some case report studies also confirmed our results that the pathological features of syphilis can help us make better diagnosis. In study by Kopelman et al. [29] the researchers showed that the skin lesions and dermatopathological analysis showed a pemphigus-like presentation of secondary syphilis. However, other related methods can help pathological studies to make a powerful decision in these patients, for example Müller et al. [30] reported that the combination of PCR and focus-floating microscopy, as the most sensitive method, could provide additional results for the histopathological diagnosis of secondary syphilis and could be useful in cases where serological tests for Treponema pallidum vaccine were ineffective.

Conclusions

The above findings led dermatologists to remain vigilant, consider "the great imitator" in the differential diagnosis, and maintain a high index of suspicion when appropriate, even facing atypical cutaneous presentations. We are convinced that our research data will be able to provide significant reference value for the dermatologist and the dermatopathologist alike.

Acknowledgments

We acknowledge the help of our colleagues, Chuguang Zhang (Department of Pathology, Shanghai Skin Disease Hospital, Shanghai 200050, China) and Danyang Zou (Department of Sexually Transmitted Disease Institute, Shanghai Skin Disease Hospital, Shanghai 200050, China). They have offered us suggestion in academic studies.

Wei Zhao, Hao Luo and Mingyuan Xu contributed equally to this study.

Conflict of interest

The authors declare no conflict of interest.

References

- 1. Santacroce L, Bottalico L, Topi S, et al. The "Scourge of the Renaissance". A short review about Treponema pallidum infection. Endocr Metab Immune Disord Drug Targets 2020; 20: 335-43.
- 2. Wang C, Hu Z, Zheng X, et al. A new specimen for syphilis diagnosis: evidence by high loads of Treponema pallidum DNA in saliva. Clin Infect Dis 2021; 73: e3250-8.
- 3. Chaudhry S, Akinlusi I, Shi T, Cervantes J. Secondary syphilis: pathophysiology, clinical manifestations, and diagnostic testing. Venereology 2023; 2: 65-75.
- 4. Hook 3rd EW. Syphilis. Lancet 2017; 389: 1550-7.
- 5. Reinehr CPH, Petersen Vitello Kalil CL, Reinehr VPH. Secondary syphilis: the great imitator can't be forgotten. Rev Assoc Med Bras (1992) 2017; 63: 481-3.
- 6. Lampros A, Seta V, Gerhardt P, et al. Oral forms of secondary syphilis: an illustration of the pitfalls set by the great imitator. J Am Acad Dermatol 2021; 84: 348-53.
- 7. Cohen SE, Klausner JD, Engelman J, Philip S. Syphilis in the modern era. Infect Dis Clin North Am 2013; 27: 705-22.
- 8. Forrestel AK, Kovarik CL, Katz KA. Sexually acquired syphilis: laboratory diagnosis, management, and prevention. J Am Acad Dermatol 2020; 82: 17-28.
- 9. Luo Y, Xie Y, Xiao Y. Laboratory diagnostic tools for syphilis: current status and future prospects. Front Cell Infect Microbiol 2021; 10: 574806.
- 10. Satyaputra F, Hendry S, Braddick M, et al. The laboratory diagnosis of syphilis. J Clin Microbiol 2021; 59: e0010021.
- 11. Bond SM, Blain ML. Diagnosis and treatment of secondary syphilis in women. J Midwifery Women's Health 2021; 66: 372-9.
- 12. Zheng S, Lin RJ, Chan YH, Ngan CC. Biological false-positive venereal disease research laboratory test in cerebrospinal fluid in the diagnosis of neurosyphilis—a case-control study. J Eur Acad Dermatol Venereol 2018; 32: 474-81.
- 13. Korenromp EL, Mahiané S, Nagelkerke N, et al. Syphilis prevalence trends in adult women in 132 countries—estimations using the Spectrum Sexually Transmitted Infections model. Sci Rep 2018; 8: 11503.
- 14. Trivedi S, Williams C, Torrone E, et al. National trends and reported risk factors among pregnant women with syphilis in the United States, 2012–2016. Obstet Gynecol 2019; 133: 27-32.
- 15. Takahashi T, Arima Y, Yamagishi T, et al. Rapid increase in reports of syphilis associated with men who have sex with women and women who have sex with men, Japan, 2012 to 2016. Sex Transmitted Dis 2018; 45: 139-43.
- 16. Balagula Y, Mattei PL, Wisco OJ, et al. The great imitator revisited: the spectrum of atypical cutaneous manifestations of secondary syphilis. Int J Dermatol 2014; 53: 1434-41.
- 17. Carolyn R, Erik A, Brian LS. Nodular secondary syphilis with associated granulomatous inflammation: case report and literature review. J Cutan Pathol 2014; 41: 370-9.
- 18. Giovanni G, Gianluca N, Antonella C, et al. Secondary syphilis masquerading as lupus vulgaris in an HIV-infected patient: a diagnosis suggested by histology. Int J STD AIDS 2018; 29: 1454-6.
- Lin JS, Eder ML, Bean SI. Screening for syphilis infection in pregnant women: updated evidence report and systematic review for the US Preventive Services Task Force. JAMA 2018; 320: 918-25.
- 20. Noda AA, Rodríguez I, Grillová L, et al. Accuracy of PCR and serological testing for the diagnosis of primary syphilis: both tests are necessary. Int J STD AIDS 2019; 30: 1087-94.

- 21. Smith MH, Vargo RJ, Bilodeau EA, et al. Oral manifestations of syphilis: a review of the clinical and histopathologic characteristics of a reemerging entity with report of 19 new cases. Head Neck Pathol 2021; 15: 787-95.
- 22. Genovese G, Nazzaro G, Coggi A, et al. Secondary syphilis masquerading as lupus vulgaris in an HIV-infected patient: a diagnosis suggested by histology. Int J STD AIDS 2018; 29: 1454-6.
- 23. Liu XK, Li J. Histologic features of secondary syphilis. Dermatology 2020; 236: 145-50.
- 24. Flamm A, Parikh K, Xie Q, et al. Histologic features of secondary syphilis: a multicenter retrospective review. J Am Acad Dermatol 2015; 73: 1025-30.
- 25. Wong ZSY, Zhou J, Zhang Q. Artificial intelligence for infectious disease big data analytics. Infect Dis Health 2019; 24: 44-8.
- 26. Dunseth CD, Ford BA, Krasowski MD. Traditional versus reverse syphilis algorithms: a comparison at a large academic medical center. Pract Labor Med 2017; 8: 52-9.
- 27. Hernandez B, Herrero P, Rawson TM, et al. Supervised learning for infection risk inference using pathology data. BMC Med Inform Decis Mak 2017; 17: 168.
- 28. Wong YKE, Lam KW, Ho KY, et al. The applications of big data in molecular diagnostics. Expert Rev Mol Diagn 2019; 19: 905-17.
- 29. Kopelman H, Lin A, Jorizzo JL. A pemphigus-like presentation of secondary syphilis. JAAD Case Rep 2019; 5: 861-4.
- 30. Müller H, Eisendle K, Bräuninger W, et al. Comparative analysis of immunohistochemistry, polymerase chain reaction and focus-floating microscopy for the detection of Treponema pallidum in mucocutaneous lesions of primary, secondary and tertiary syphilis. Br J Dermatol 2011; 165: 50-60.