Removal of airway obstruction due to presence of blood clots and the role of tranexamic acid – case report

Jaroslaw Gadomski, Mateusz Zawadka

2nd Department of Anesthesiology and Intensive Care, Medical University of Warsaw, Poland

Dear Editor,

During invasive mechanical ventilation, the physiological mechanisms of clearing secretions from the bronchial tree are impaired. Factors affecting this process include inhibition of the cough reflex and ciliary movement in the airways and the use of sedating drugs. The standard clinical practice is the suctioning of the residual secretions in the bronchial tree performed blindly with a suction catheter. Repeated introduction of the catheter may lead to mechanical injury of the respiratory tract mucosa [1].

A forty-year-old man had been brought to the emergency room department after sustaining a traumatic head injury causing intracranial hematoma located in the posterior cranial cavity and traumatic brain oedema. He was subsequently transferred to the Intensive Care Unit (ICU) where a tracheostomy was performed due to the lack of neurological improvement, Glasgow Coma Scale (GCS) of 4 points.

During the course of hospitalization, the patient developed *Acinetobacter baumannii* pneumonia. On the 11th day of treatment, progressing ventilation problems were observed and the following parameters were noted: decreased tidal volumes, increase in ventilation pressure, and a sudden increase in carbon dioxide levels as seen in the arterial blood gas test.

Urgent bronchofibroscopy was performed through a tracheostomy tube and a large clot around the bifurcation of the trachea impairing the patency of both main bronchi was found (Figure 1). Several attempts were made to aspirate the clot with the suction channel of the bronchofibroscope, followed by the use of endoscopic forceps, and by using external suction on the tracheostomy tube (Figure 2). Re-inspection of the airways revealed Anaesthesiol Intensive Ther 2022; 54, 2: 190-193

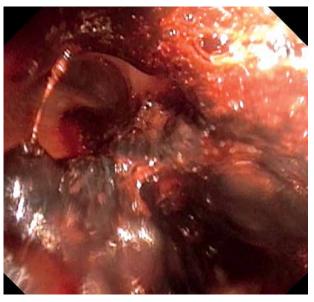

FIGURE 1. Clot in the tracheal bifurcation

CORRESPONDING AUTHOR:

Dr. Mateusz Zawadka, 2nd Department of Anesthesiology and Intensive Care, Medical University of Warsaw, Warsaw, Poland, e-mail: mzawadka@wum.edu.pl a severely hyperaemic and oozing area of the mucosa around the bifurcation of the trachea (Figure 3). Due to the extensive mucosal damage, repeated rinsing of the airways several times with norepinephrine solution (4 mg in 250 mL of cold saline) was done and resulted in the resolution of bleeding. Laboratory tests showed no abnormalities in the number of platelets and coagulogram (aPTT, PT, fibrinogen). Subsequently, the patient received a prophylactic dose of enoxaparin.

On the 13th day, the patient was noted to have decreasing levels of oxygen saturation in the blood and the recurrence of ventilation problems was observed. Bronchofibroscopy confirmed the presence of another clot in the area of the bifurcation of the trachea. Several unsuccessful attempts were made to remove the clot using suction and biopsy forceps. Computed tomography angiography of the chest revealed only the presence of a clot (Figure 4). Another round of unsuccessful attempts to remove the clot was done by using lavage, suctioning through the bronchofibroscope working channel, and biopsy forceps. Due to worsening respiratory acidosis and the need for ventilation with 100% oxygen to maintain adequate oxygenation, an attempt was made to remove the clot with the use of increased suction through the endotracheal tube. The tracheostomy tube was then replaced with an endotracheal tube, where bronchofibroscopy was used to position the tube in direct contact with the clot. After the bronchofibroscope was removed, suction was connected to the endotracheal tube and the clot was slowly pulled out along with the tracheal tube [2].

Upon repeated visual inspection, the airways were once again oozing at the mucosal surface of the trachea (Figure 3).

Due to rebleeding, nebulization with tranexamic acid was opted for (off-label use) instead of rinsing the airway mucosa with noradrenaline solution. Nebulisations with 250 mg of tranexamic acid were performed 3 times every 8 hours using a stan-

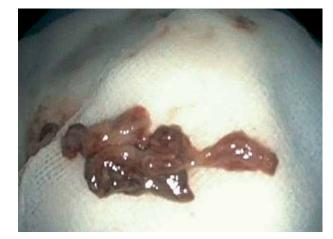

FIGURE 2. The clot partially removed from the tracheal bifurcation

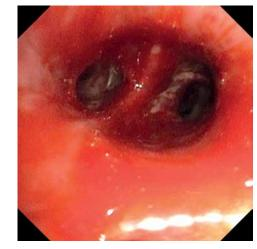

FIGURE 3. Bronchoscopic view of bifurcation of trachea after clot extraction

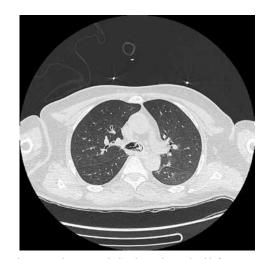

FIGURE 4. Computed tomography scan with the clot in the tracheal bifurcation

dard nebulization kit attached to the ventilator tubing system. Twenty-four hours after initiation of tranexamic acid nebulization, follow-up bronchofibroscopy was performed; it showed a largely healed mucosal surface in the area of the bifurcation of the trachea (Figure 5). No rebleeding or clot formation was observed in the following days and the mucosa of the airway was healed upon visual inspection.

Bronchofibroscopy is both a diagnostic and therapeutic method with the capability of aspiration of secretions or the use of specialised tools such as biopsy forceps. One drawback

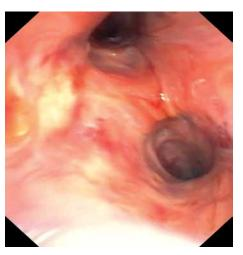

FIGURE 5. Next day follow-up after nebulization with tranexamic acid

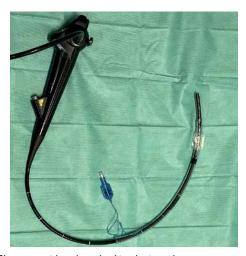

FIGURE 6. Bronchofibroscope with endotracheal intubation tube

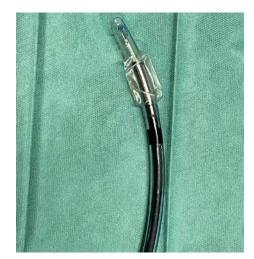

FIGURE 7. Bronchofibroscope with endotracheal intubation tube

is the progressive miniaturisation of equipment that limits the suction power used during operations and removal of the formed clot in narrow airways.

Some cases may require the use of a suction pressure that is higher than

that available in bronchoscopic devices. The procedure was performed using the Olympus BF-1TQ170 bronchofibroscope (Olympus European, Hamburg, Germany) with a 2.8 mm working port and a nominal suction force of 100 mmHg. Due to the presence of a large clot around the bifurcation of the trachea, a set consisting of an ID 7.5 mm endotracheal tube was used on the bronchofibroscope (Figures 6 and 7), thus making it possible to remove the clot that might potentially cause complete airway obstruction.

Tranexamic acid, a synthetic amino acid with anti-haemorrhagic properties, works by blocking the conversion of plasminogen to plasmin. Its primary indication is the prevention of bleeding caused by generalised fibrinolysis and bleeding associated with fibrinolytic drugs [3-5]. It is registered in Poland and can be given through intravenous and oral routes. Some literature reports that other modalities of tranexamic acid can be used, such as inhalation in the form of nebulization [6-10] and endobronchial administration [11-13]. The inhalation form allows the deposition of a substance that acts directly at the mucosal site, therefore inhibiting superficial bleeding and accelerating the reconstruction of the respiratory mucosa.

Oral or intravenous tranexamic acid is used at a dose of $20-25 \text{ mg kg}^{-1}$ body weight. When nebulised in patients, a dose of 250 mg of tranexamic acid in 5 mL of saline is sufficient to act directly on the injury site [14]. The nebuliser connected to the respirator enables the production of aerosol particles having the size of 0.5–5 mm that allows movement and transport with gases to the mucosa of the respiratory system.

Due to anatomical conditions, the catheter used to clear the bronchial tree secretions damages the area of the bifurcation of the trachea and typically goes to the right bronchus. Deterioration of ventilation as manifested by an increase in ventilation pressures or limitation of tidal volumes would prompt healthcare workers to suction and evacuate secretions, which may cause repetitive damage to the airway surface, leading to bleeding and clot formation.

The gold standard in removal of the endobronchial clot is rigid bronchoscopy. This method is rarely used by anaesthetists and is predominantly used in highly specialised centres [15]. There are reports in the literature of attempts to locally dissolve the clot in the airways using the administration of tissue plasminogen activator [16], streptokinase [17] or cryoablation [15]. There are also case reports of the use of a Fogarty catheter to extract the clot from the airway [18]. Dissolving the clot only results in the removal of a mechanical blockage and still fails to address the cause of its formation.

The usage of bronchofibroscopy along with additional tools such as forceps or endoscopic baskets does not guarantee success. In the event of unsuccessful endoscopic removal, further attempts may be made by applying a larger and localised suction source. An alternative is to place the end of the endotracheal tube under direct vision to see the clot. After removal of the fiberscope, an increase in suction pressure may be used to remove the blockage along with the endotracheal tube (2) while keeping in mind the potential complication of airway barotrauma associated with the procedure.

In many centres standard practice in airway bleeding is rinsing the damaged mucosa with a cold saline solution or with solutions containing a vasoconstrictive agent. Yet there are also reports of the usage of substances that directly affect the coagulation cascade such as intravenous tranexamic acid, which may be associated with some thrombotic complications [19]. Some literature also states the beneficial use of inhaled tranexamic acid [6–10, 20, 21].

In this case of our patient, who manifested with recurrent bleeding and airway obstruction secondary to blood clots, the use of tranexamic acid for nebulisation was utilised at the lower dose compared to the dose used in infusion.

Prompt termination of superficial bleeding arising from the mucosa led to rapid healing of the damaged tissue, preventing formation of another potentially fatal airway obstruction.

ACKNOWLEDGMENTS

- 1. Financial support and sponsorship: none.
- 2. Conflict of interest: none.

REFERENCES

- Maggiore SM, Lellouche F, Pignataro C, et al. Decreasing the adverse effects of endotracheal suctioning during mechanical ventilation by changing practice. Respir Care 2013; 58: 1588-1597. doi: 10.4187/respcare.02265.
- Bodenham AR. Removal of obstructing blood clot from the lower airway: an alternative suction technique. Anaesthesia 2002; 57: 40-43. doi: 10.1046/j.1365-2044.2002.02273.x.
- Almuwallad A, Cole E, Ross J, Perkins Z, Davenport R. The impact of prehospital TXA on mortality among bleeding trauma patients: a systematic review and meta-analysis. J Trauma Acute Care Surg 2021; 90: 901-907. doi: 10.1097/TA. 000000000003120.
- Al-Jeabory M, Szarpak L, Attila K, et al. Efficacy and safety of tranexamic acid in emergency trauma: a systematic review and meta-analysis. J Clin Med 2021; 10: 1030. doi: 10.3390/jcm10051030.
- Al-Jeabory M, Gasecka A, Wieczorek W, Mayer-Szary J, Jaguszewski MJ, Szarpak L. Efficacy and safety of tranexamic acid in pediatric trauma patients: evidence from meta-analysis. Am J Emerg Med 2021; 49: 404-405. doi: 10.1016/j.ajem.2021. 02.009.
- Wand O, Guber E, Guber A, Epstein Shochet G, Israeli-Shani L, Shitrit D. Inhaled tranexamic acid for hemoptysis treatment: a randomized controlled trial. Chest 2018; 154: 1379-1384. doi: 10.1016/ j.chest.2018.09.026.
- Hankerson MJ, Raffetto B, Mallon WK, Shoenberger JM. Nebulized tranexamic acid as a noninvasive therapy for cancer-related hemoptysis. J Palliat Med 2015; 18: 1060-1062. doi: 10.1089/ jpm.2015.0167.
- Alabdrabalnabi F, Alshahrani M, Ismail N. Nebulized tranexamic acid for recurring hemoptysis in critically ill patients: case series. Int J Emerg Med 2020; 13: 45. doi: 10.1186/s12245-020-00304-x.
- Dhanani JA, Roberts J, Reade MC. Nebulized tranexamic acid therapy for hemoptysis associated with submassive pulmonary embolism. J Aerosol Med Pulm Drug Deliv 2020; 33: 12-14. doi: 10.1089/jamp.2019.1534.
- Dempsey J, Jones M, Bronner J, Greer C, Howington G. Inhaled tranexamic acid for massive hemoptysis in the setting of oral anticoagulation: a case report. Clin Pract Cases Emerg Med 2020; 4: 572-575. doi: 10.5811/cpcem.2020.7.48525.
- Márquez-Martín E, Vergara DG, Martín-Juan J, Flacón AR, Lopez-Campos JL, Rodríguez-Panadero F. Endobronchial administration of tranexamic acid for controlling pulmonary bleeding: a pilot study. J Bronchology Interv Pulmonol 2010; 17: 122-125. doi: 10.1097/LBR.0b013e3181dc8c17.
- Zamani A. Bronchoscopic intratumoral injection of tranexamic acid to prevent excessive bleeding during multiple forceps biopsies of lesions with a high risk of bleeding: a prospective case series. BMC Cancer 2014; 14: 143. doi: 10.1186/1471-2407-14-143.
- Márquez-Martín E, Vergara DG, Martín-Juan J, Flacón AR, Lopez-Campos JL, Rodríguez-Panadero F. Endobronchial administration of tranexamic acid for controlling pulmonary bleeding: a pilot study. J Bronchol Interv Pulmonol 2010; 17: 122-125. doi: 10.1097/LBR.0b013e3181dc8c17.
- Segrelles Calvo G, De Granda-Orive I, López Padilla D. Inhaled tranexamic acid as an alternative for hemoptysis treatment. Chest 2016; 149: 604. doi: 10.1016/j.chest.2015.10.016.
- Rosell A, Stratakos G. Therapeutic bronchoscopy for central airway diseases. Eur Respir Rev 2020; 29: 190178. doi: 10.1183/16000617.0178-2019.
- Anderson D, De la Cruz P, Dellavolpe J, Walter R. Endobronchial blood clot extraction with tissue plasminogen activator. Chest 2016; 150: 996A.

- Vajo Z, Parish JM. Endobronchial thrombolysis with streptokinase for airway obstruction due to blood clots. Mayo Clin Proc 1996; 71: 595-596. doi: 10.4065/71.6.595.
- Wong B. The use of a Fogarty catheter in a case of an endobronchial blood clot in a laryngectomy patient. Int J Otolaryngol Head Neck Surg 2015; 6: 118-120. doi: 10.5005/jp-journals-10001-1238.
- Hunt BJ. The current place of tranexamic acid in the management of bleeding. Anaesthesia 2015; 70 Suppl 1: 50-53, e18. doi: 10.1111/anae.12910.
- Haghi M, van den Oetelaar W, Moir LM, et al. Inhalable tranexamic acid for haemoptysis treatment. Eur J Pharm Biopharm 2015; 93: 311-319. doi: 10.1016/j.ejpb.2015.04.015.
- Mervau J, Seamon J, Jones JS. BET 1: does inhaled tranexamic acid reduce morbidity in adults with haemoptysis? Emerg Med J 2020; 37: 45-46. doi: 10.1136/emermed-2019-209314.2.