Quiz

WHAT IS YOUR DIAGNOSIS?

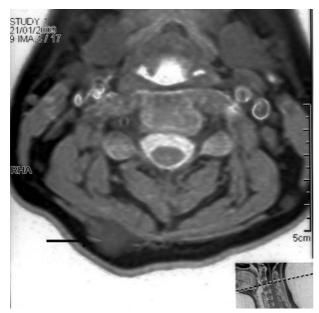

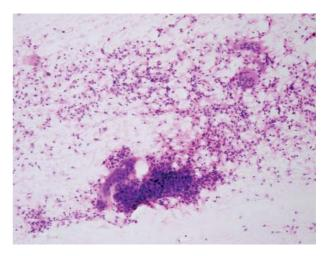

Fig. 1 Fig. 2

A 19-year-old woman was admitted to the hospital because of a neck tumour noticed by the patient 6 months earlier. The MRI study revealed a tumour 23 mm in diameter, located in the soft tissues of the nape (Fig. 1). The tumour was well demarcated from the surrounding tissues and it had no connection with the skin or cervical vertebral column. Fine needle aspiration (FNA) biopsy was done. The microscopic picture of the smears obtained during FNA is presented (Fig. 2 - 4).

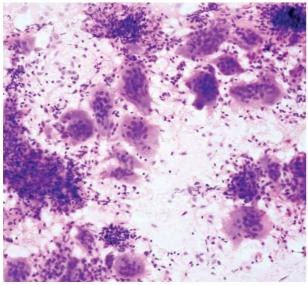

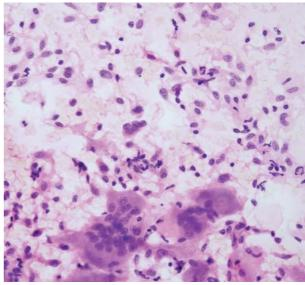

Fig. 3

Janusz Ryś¹, Sonia Dyczek² Department of Tumour Pathology¹ and Department of Diagnostic Imaging², Center of Oncology, ul. Garncarska 11, 31-115 Kraków, phone +48 12 421 20 98, e-mail: z5rys@cyf-kr.edu.pl

Answers should be sent to the Editorial Office by 30.06.2009. The correct answer will be announced in the next issue of the *Polish Journal of Pathology*. All participants with the highest number of correct answers to the quizzes published in vol. 60 (4 issues) will be entered into the prize draw for a book.