## Giant inflammatory linear verrucous epidermal nevus: difficulties in the management

Beata Bień, Ewa Wójcik, Iwona Chlebicka, Jacek C. Szepietowski

Department of Dermatology, Venereology, and Allergology, Wroclaw Medical University, Wroclaw, Poland

Adv Dermatol Allergol 2023; XL (4): 587–589 DOI: https://doi.org/10.5114/ada.2023.128684

Inflammatory linear verrucous epidermal nevus (ILVEN) is a rare, pruritic, erythematous, scaly epidermal nevus that spreads along the Blaschko's lines. It is usually located unilaterally on the left lower extremity, has an early age of onset, and is predominant in females [1]. However, several atypical cases of ILVEN, such as familial occurrence and adult onset [2], generalized [3], or giant lesions [4], have been reported. So far, various therapeutic approaches have been described, including the use of topical agents [5–7], systemic medications [8, 9], physical modalities [10, 11], and surgical excision [4, 12]. Because the predominance of any of the methods have not been proven, the treatment choice should depend on the patient's age, location and the size of the lesions.

This report presents the case of a 69-year-old man who was admitted to our dermatology department for examination of a giant linear tumour on his left lower extremity. He had a history of hypertension, diabetes mellitus, mixed hyperlipidaemia, atrial fibrillation and flutter, atherosclerotic cardiovascular disease, varicose veins of lower extremities, cerebral infarction in the past, and he was on numerous medications due to above-mentioned conditions

Clinical examination revealed a brown, verrucous, hyperkeratotic tumour on the dorsum of the left foot extending to the lateral ankle and posterior surface of the lower leg. Erythematous papules were present above the tumour, which formed along the Blaschko's lines reaching from the left popliteal fossa, through the posterior surface of the thigh, and to the left buttock (Figures 1 A, C). The patient reported that erythematous lesions in the left popliteal fossa with mild pruritus had been present and stable in this form since his childhood. However, for the last 2 years, the patient had noticed the expansion of the verrucous lesion on the lower leg, but he denied the presence of pruritus. Family history was negative for any dermatological disorders.

According to the clinical presentation, the differential diagnosis included ILVEN and carcinoma cuniculatum. To

conduct a histological examination, samples of tissue of the lesions from the lateral ankle and the gluteal region were taken. Histology showed thickening of the epidermis, hyperkeratosis with alternate parakeratosis, acanthosis, and perivascular inflammatory infiltrates in the dermis (Figure 2). Based on clinical and histopathological findings, the patient was diagnosed with a giant ILVEN. Because of the giant size of the patient's lesions, we decided to deploy a combined treatment. Initially, the patient had undergone simple surgical excision and closure of the plaques below the gluteal region followed by resection of the tumour on the dorsum of the left foot after 5 months (Figures 1 A–D). The postoperative period was uneventful, and no recurrence was observed.

Subsequently, due to the patient's serious cardiovascular diseases, we decided to implement cryosurgery as the method of treatment, which was applied to the tumour on the posterior surface of the lower leg. During the procedures, the nozzle of the cryogun spray was held 1 cm from the lesion throughout the freezing. Deep freezing was continued until the moment that it required approximately 1 min thawing time without repeating. The treatment by cryodestruction has been executed once a month in 8 stages until now. Additionally, the patient was instructed to apply a solution containing 0.5% 5-FU and 10% salicylic acid twice a day on 2 selected areas: the lesions above and below the lateral ankle.

In the 12-month follow-up period since the first excision, no recurrences have been found in the surgically treated areas. The hyperkeratotic component of the lesion undergoes monthly cryosurgery treatment; however, the lesion extends. The areas treated with 5-FU and salicylic acid also progressed (Figures 1 C, D). The treatment has been well-tolerated – so far, no clinically important side effects or complications have developed.

Inflammatory linear verrucous epidermal nevus was first described by Altman and Mehregan in 1971 [1]. They suggested that ILVEN tends to be highly resistant to any form of treatment. Differential diagnosis of ILVEN

Address for correspondence: Prof. Jacek C. Szepietowski, Department of Dermatology, Venereology, and Allergology, Wroclaw Medical University, Chałubińskiego 1 St, 50-368 Wroclaw, Poland, phone: +48 601 534 853, e-mail: jacek.szepietowski@umw.edu.pl Received: 25.02.2023, accepted: 23.05.2023.

This is an Open Access article distributed under the terms of the Creative Commons Attribution-NonCommercial-ShareAlike 4.0 International (CC BY-NC-SA 4.0). License (http://creativecommons.org/licenses/by-nc-sa/4.0/)

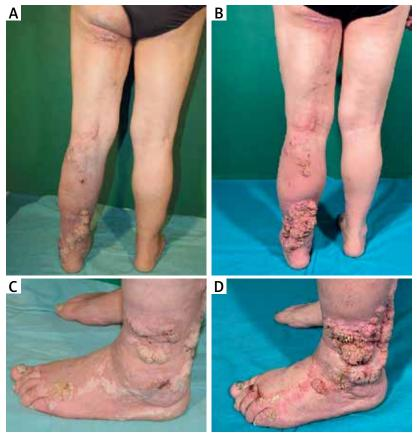

**Figure 1.** Inflammatory linear verrucous epidermal nevus (ILVEN) on lower left extremity: posterior surface before **(A)** and after **(B)** surgical treatment and cryosurgery; dorsum of the foot and lateral ankle before **(C)** and after **(D)** surgical treatment and 0.5% 5-FU with 10% salicylic acid solution applications

includes linear psoriasis, lichen striatus, linear Darier disease, linear porokeratosis, linear lichen planus, and carcinoma cuniculatum [4]. To date, no single ILVEN therapy has been proven to be effective in most patients. In reviewing the literature, the descriptions of success-

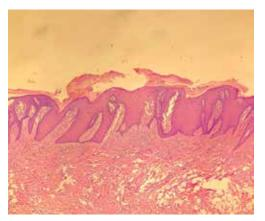

**Figure 2.** Histopathology showing thickening of the epidermis, hyperkeratosis with alternate parakeratosis, acanthosis, and perivascular inflammatory infiltrates in the dermis (H and E, 40 × magnification)

ful treatment with tacrolimus [5], topical steroids [6], and 5-FU [7] were found. In the cases of large ILVEN lesions resistant to topical treatment, studies showed promising results of systemic treatment with oral acitretin [3] and anti-TNF antibodies such as etanercept [8] and adalimumab [9]. Other studies presented successful treatment with a 308-nm excimer laser [10] and carbon dioxide laser [11]. Surgical treatment is presented most frequently in cases of giant and extensive lesions [4, 12].

Cryosurgery seems to be one of the methods used less frequently in the treatment of ILVEN. This surgical technique consists of freezing to achieve the destruction of tissue. The mechanism of damage is complex and involves intracellular ice crystal formation, electrolyte concentration, thrombosis and stasis in vessels, and inflammation through immunological response after freezing [13]. Only a few studies concerning the treatment of ILVEN with cryotherapy have been published. In 1983, Fox and Lapins [14] examined the efficacy of numerous methods or treatment of a disfiguring, extensive ILVEN in the case of a teenage girl. Cryotherapy using liquid nitrogen proved to be the most successful, and it was used to treat almost all this patient's lesions with good cos-

metic results. This study also presented some positive results of using topical 5-FU, but the effects were less effective than cryosurgery. In a different study, Lapidoth *et al.* [15] presented the results of cryosurgery of 71 patients with verrucous epidermal nevus (VEN). Treatment results of patients with ILVEN were variable: 2 patients achieved 75–100% lesion clearance, 2 patients achieved 25–50% lesion clearance, and 2 patients achieved < 25% lesion clearance. Partial recurrence, 13 and 16 months after the end of treatment, was noted in 2 of the 4 patients, with fair to excellent response.

Our patient has been treated with cryosurgery, surgical excision, and 0.5% 5-FU with 10% salicylic acid solution. Although treatment efficacy with 5-FU [7] and cryosurgery [15] has been reported in the literature, the satisfactory effect in our case is observed only in the surgically treated areas.

In conclusion, there is no single therapy that has been found to be effective in all cases. Depending on size, localization of lesions, and the age and general condition of the patient, different methods of treatment may be considered. The most successful method in our case of giant ILVEN was surgical excision.

## Conflict of interest

The authors declare no conflict of interest.

## References

- 1. Altman J, Mehregan AH. Inflammatory linear verrucose epidermal nevus. Arch Dermatol 1971; 104: 385-9.
- 2. Goldman K, Don PC. Adult onset of inflammatory linear verrucous epidermal nevus in a mother and her daughter. Dermatology 1994; 189: 170-2.
- 3. Renner R, Rytter M, Sticherling M. Acitretin treatment of a systematized inflammatory linear verrucous epidermal naevus. Acta Derm Venereol 2005; 85: 348-50.
- 4. Behera B, Devi B, Nayak BB, et al. Giant inflammatory linear verrucous epidermal nevus: successfully treated with full thickness excision and skin grafting. Indian J Dermatol 2013: 58: 461-3.
- 5. Mutasim DF. Successful treatment of inflammatory linear verrucous epidermal nevus with tacrolimus and fluocinonide. J Cutan Med Surg 2006; 10: 45-7.
- Wollina U, Tchernev G. ILVEN Complete remission after administration of topical corticosteroid (case review). Georgian Med News 2017; 263: 10-3.
- 7. Al Abadie M, Parveen S, Al-Rubaye M. Effective treatment of inflammatory linear verrucous epidermal nevus with pulsed 5- fluoruracil therapy. J Dermatol Dis 2018; 5: 276.
- 8. Renner R, Colsman A, Sticherling M. ILVEN: is it psoriasis? Debate based on successful treatment with etanercept. Acta Derm Venereol 2008; 88: 631-2.
- 9. Özdemir M, Balevi A, Esen H. An inflammatory verrucous epidermal nevus concomitant with psoriasis: treatment with adalimumab. Dermatol Online J 2012; 18: 11.
- 10. Grgurich E, Gupta N, Owen R, Purcell SM. Inflammatory linear verrucous epidermal nevus responsive to 308-nm excimer laser treatment. Cutis 2018; 102: 111-4.

- 11. Ulkur E, Celikoz B, Yuksel F, Karagoz H. Carbon dioxide laser therapy for an inflammatory linear verrucous epidermal nevus: a case report. Aesthetic Plast Surg 2004; 28: 428-30.
- 12. Lee BJ, Mancini AJ, Renucci J, et al. Full-thickness surgical excision for the treatment of inflammatory linear verrucous epidermal nevus. Ann Plast Surg 2001; 47: 285-92.
- 13. Gage AA, Baust J. Mechanisms of tissue injury in cryosurgery. Cryobiology 1998; 37: 171-86.
- 14. Fox BJ, Lapins NA. Comparison of treatment modalities for epidermal nevus: a case report and review. J Dermatol Surg Oncol 1983; 9: 879-85.
- 15. Lapidoth M, Israeli H, Ben Amitai D, Halachmi S. Treatment of verrucous epidermal nevus: experience with 71 cases. Dermatology 2013; 226: 342-6.